

# SARS-CoV-2 induced myocarditis: Current knowledge about its molecular and pathophysiological mechanisms

DOMENICO MARIA CARRETTA<sup>1,§</sup>; MARINA DI DOMENICO<sup>2,§</sup>; ROBERTO LOVERO<sup>3</sup>; ROBERTO ARRIGONI<sup>4</sup>;  
ANGELIKA ELZBIETA WEGIERSKA<sup>5</sup>; MARIAROSARIA BOCCHELLINO<sup>2,\*</sup>; ANDREA BALLINI<sup>2,6,\*</sup>; IOANNIS ALEXANDROS CHARITOS<sup>7,#</sup>;  
LUIGI SANTACROCE<sup>5,‡</sup>

<sup>1</sup> AOU Policlinico Consorziale di Bari-Ospedale Giovanni XXIII, Cardiology Unit, Policlinico University Hospital of Bari, Bari, 70124, Italy

<sup>2</sup> Department of Precision Medicine, University of Campania Luigi Vanvitelli, Naples, 80138, Italy

<sup>3</sup> AOU Policlinico Consorziale di Bari-Ospedale Giovanni XXIII, Clinical Pathology Unit, Policlinico University Hospital of Bari, Bari, 70124, Italy

<sup>4</sup> CNR Institute of Biomembranes, Bioenergetics and Molecular Biotechnologies (IBIOM), Bari, 70125, Italy

<sup>5</sup> Department Interdisciplinary of Medicine, University of Bari Aldo Moro, Bari, 70124, Italy

<sup>6</sup> School of Medicine, University of Bari Aldo Moro, Bari, 70124, Italy

<sup>7</sup> Department of Emergency and Urgency, National Poisoning Centre, Riuniti University Hospital of Foggia, Foggia, 71122, Italy

**Key words:** Viruses, Infections, SARS-CoV-2, Pandemics, Myocarditis, Molecular diagnosis

**Abstract:** The existence of an inflammatory process in the heart muscle, related to a progressive worsening of myocardial function, different etiopathogenetic mechanisms concur and often overlap, thus making the diagnosis and the therapeutic approach complex. As the COVID-19 pandemic progresses, the effects of the disease on the organ systems and in particular on the cardiovascular system are becoming more and more profound. Cardiac involvement is a well-known event with a high percentage of findings in the heart's magnetic field, even in asymptomatic areas. There are numerous uncertainties regarding their evolution, in the long and short term, due not only to a difficult to determine the varied clinical expression and the rarely performed intramyocardial biopsy which additionally presents diagnostic problems but also in part to different clinical prognosis. Today, the new SARS-CoV-2 virus that uses the angiotensin converting enzyme 2 (ACE2) which is present at high levels in myocardial cells as its entrance it can create even severe heart injury. The pathophysiology in all of these cases can involve multiple immune and non-immune mechanisms within organs and vessels and can be occur in the clinical phases. Possible mechanisms of direct and indirect myocardial infarction in patients with COVID-19 include additional lesion and oxygen-rich and generalized inflammation response with myocardial immune hyperactivity (myocarditis). Therefore, these can occur through the excessive release of cytokines, the presence of thrombocytopenia, endocrine damage, heart failure, arrhythmias and more. Patients can show average signs of myocardial damage, and some develop spontaneous cardiac complications, such as heart failure, arrhythmias and, rarely, rare cardiogenic disorders. Pathophysiology in all of these may involve multiple mechanisms within the cytokine cephalic membrane, endocrine damage and thrombogenicity. The diagnosis of this myocardial injuri is mainly based on the myocardial enzyme troponin. This viewpoint paper explains today's knowledge on viral myocarditis, in particular that from SARS-CoV-2 infection, if there is a connection with other possible biomolecular pathogenetic factors that can influence its natural course. In fact, it is for this reason that the pathogenetic mechanisms are analyzed and described. At the same time, its possible interaction with other parameters that are documented risk factors for cardiovascular disease was examined. Although these biomolecular findings were mainly related to necrotic parts of the myocardium, it is important to recognize that myocardial damage early for a better approach and prognosis.

\*Address correspondence to: Andrea Ballini, andrea.ballini@me.com;  
Mariarosaria Boccellino, mariarosaria.boccellino@unicampania.it

§Contributed equally as co-first authors

#These authors contributed equally to this work

Received: 29 October 2021; Accepted: 22 December 2021

## Introduction

The existence of an inflammatory process in the heart muscle, related to a progressive worsening of myocardial function, has been known for at least two centuries. Myocarditis is



inflammation of the myocardium, and is diagnosed based on certain histological, immunological and immunohistochemical criteria. Indeed, myocarditis can be caused by infectious and non-infectious agents (as in the cases of certain intoxications and others) (Fig. 1) (Valiton et al., 2020; Basso et al., 2013; Pandey and Rajasurya, 2021; Olson, 2018; Lovreglio et al., 2006; Charitos et al., 2020; Pennisi et al., 2020).

Inflammatory cell infiltrates of the myocardium can develop mainly of three different etiopathogenetic mechanisms: idiopathic, autoimmune, and infectious. Sometimes different etiopathogenetic mechanisms concur and overlap, thus making the diagnosis and the therapeutic approach complex. Thus, the etiology of myocarditis is, in fact, extremely heterogeneous, including infectious and non-infectious agents, immune

mechanisms and genetic factors, which would justify a greater individual susceptibility to develop an autoimmune reaction capable of causing inflammatory infiltration of the myocardium (Krejci et al., 2016; Bracamonte-Baran and Čiháková, 2017). The infectious etiology can be supported by viral agents, including Enterovirus, Adenovirus (ADV), Coxsackievirus (CVB3), Cytomegalovirus (CMV), Epstein-Barr virus (EBV), Human immunodeficiency virus-1 (HIV-1). In addition, bacterial agents such as *Borrelia* or intracellular bacteria such as *Rickettsia* spp. but also fungi, protozoa and other infectious agents can be involved (Table 1) (Krejci et al., 2016; Ammirati et al., 2021).

SARS-CoV-2 infection by COVID-19 has reached pandemic proportions and is undoubtedly a major problem

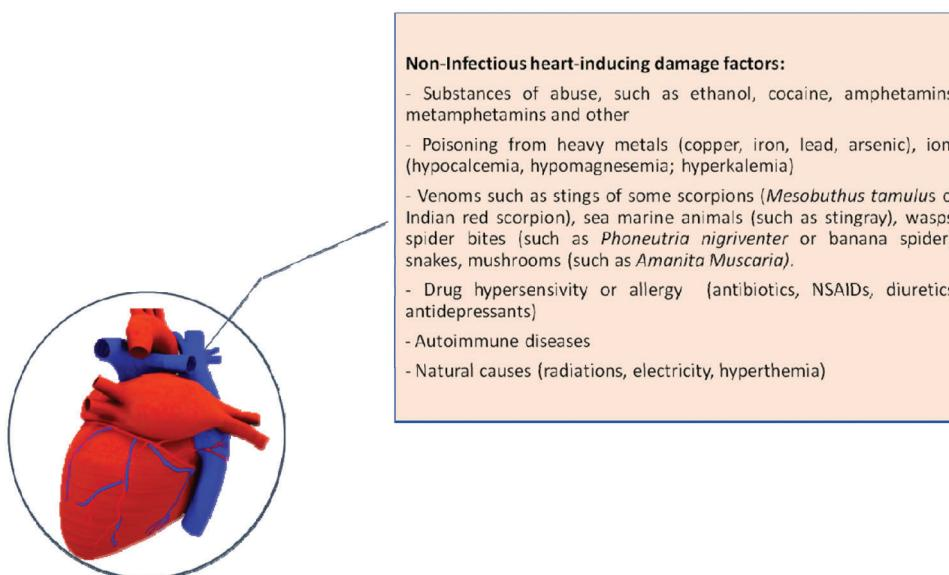

FIGURE 1. Some non infectious Heart-induce damage factors. Credits: Original figure by I. A. Charitos.

TABLE 1

**Microbial agents involved in etiology of infective myocarditis**

Infectious heart-induce damage factors				
Virus	Bacteria	Fungi	Protozoa	
Adenovirus (ADV)	<i>Brucella</i> spp.	<i>Actinomyces</i>	Entamoeba	
Coxsackie virus (CVB3)	<i>Clostridia</i> spp.	<i>Aspergillus</i>	Leishmania	
Epstein-Barr virus (EBV)	<i>Corynebacterium diphtheriae</i>	<i>Blastomyces</i>	Trypanosoma	
Coronaviruses (MERS-CoV, SARS-CoV, SARS-CoV-19)	<i>Gonococcus</i>	<i>Candida</i> spp.	Toxoplasma gondii	
Cytomegalovirus (CMV)	<i>Haemophilus</i>	<i>Coccidioides</i>		
Enteric cytopathic human orphan virus (Echovirus)	<i>Legionella</i>	<i>Cryptococcus</i>		
Hepatitis B (HBV)	<i>Meningococcus</i>	<i>Histoplasma</i>		
Human Herpes virus 6 (HHV-6)	<i>Mycobacterium</i>	<i>Nocardia</i>		
Human immunodeficiency virus-1(HIV)	<i>Mycoplasma</i>	<i>Sporothrix</i>		
Influenza virus B	<i>Pneumococcus</i>			
Mumps virus	<i>Chlamydia psittaci</i>			
Smallpox virus	<i>Salmonella</i> spp.			
Parvovirus B19 (PB19)	<i>Staphylococcus</i> spp.			
Poliovirus	<i>Group A Streptococcus</i> (GAS)			
Vaccinia virus (VACV or VV)	<i>Tropheryma whippleii</i>			
Varicella-zoster virus (VZV)	<i>Rickettsia</i> spp.			
	<i>Spirochaeta</i> spp.			
	( <i>Borrelia, Leptospira, Treponema pallidum</i> )			

for health systems worldwide. Until today, 09 September 2021, we have 222.406.582 confirmed cases with 4.592.934 deaths and 5.352.927.296 vaccine doses have been administered (Santacroce *et al.*, 2020a; WHO, 2021). As our knowledge of the natural history of the disease increases day by day, we find that very little is known about specific high-risk groups, such as patients with pre-existing cardiovascular disease, and in particular patients with heart failure (HF). Cardiac arrhythmias have been noted in the two previous pandemics SARS and MERS. In the first, tachyarrhythmias were the most common. Understandably, any such information acquires special weight, as it helps both prognostically and therapeutically. In addition, cardiac involvement in COVID-19 infection, contrary to popular belief, is much more common. Cases of cardiomyopathy and myocarditis have been described in patients with severe SARS-CoV-2 infection and all data indicate a worse prognosis in these cases (Carretta *et al.*, 2021; Ho *et al.*, 2020; Siripanthong *et al.*, 2020; Alhogbani, 2016).

#### Methods/Materials

For the present study we have performed the most significant literature in the field of biomolecular mechanisms regarding viral myocarditis in general. In addition, targeted articles were sought that had for patients who were identified as suffering from COVID-19-induced acute myocarditis for both blood chemistry, instrumental and autopsy research. For this research we used the PubMed database, Elsevier Connect, Cochrane Library, Web of Science, Embase, conducting manual searches on Google Scholar, and using the bibliographies of the articles. In addition, articles that he considered to be similar content to those found were excluded, for a period of six months of research.

#### The virus-induced myocarditis

Acute viral myocarditis is a relatively rare disease and is an inflammatory reaction of the myocardium that is mobilized by infectious causes (viruses) and is diagnosed with histological, immunological and immunohistochemical criteria. In recent years it has also been defined with the term "inflammatory cardiomyopathy" to describe the close association between myocarditis and subsequent dilated cardiomyopathy. The pathophysiology of viral myocarditis presupposes the "synergy" of two factors: the viral spread in the myocardium and the subsequent immune response. Hence, the initial invasion of myocardial cells by the virus (acute phase) leads to the mobilization of the immune system, culminating in the production of antibodies against the virus which, however, cross-react with antigens of the myocardial cells and thus cause the final myocardial damage (subacute phase with clinical signs), leading to complete healing or the development of dilated cardiomyopathy (chronic phase) (Krejci *et al.*, 2016; Carretta *et al.*, 2021). So, the diagnosis of viral myocarditis can be based on clinical signs, histopathological examination, immuno-haematochemical tests, detection of genetic material of viruses through molecular techniques (PCR), presence of anti-heart autoantibodies, imaging techniques (ultrasound,

etc.) and instrumental techniques (ECG, etc.) (Könemann *et al.*, 2020; Valiton *et al.*, 2020).

#### (a) Clinical signs and diagnosis

Cardiac involvement during a viral infection is usually favored both by the characteristics of the host (genetic, immunological factors, age), and by the virulence and different cardiac tropism of the infecting agent. Several studies conducted on mouse models of viral myocarditis highlighted the importance of genetic factors, in determining different degrees of susceptibility to infection and severity of histological damage, even in the face of infections caused by the same virus, probably related to particular haplotypes of the major histocompatibility complex (Basso *et al.*, 2013; Kang and An, 2021). There are also some physiological conditions recognized as unfavorable, such as pregnancy or physical exercise. In several cases the causative agent remains unidentifiable and therefore is defined as "diopathic myocarditis", which are however, in most cases, attributed to a viral infection investigated when the direct myo-cytolysis phase has now passed (Ammirati *et al.*, 2021; Blauwet and Cooper, 2010).

To better understand the etiopathogenetic mechanisms of viral infection, it may be useful to consider all the myocarditis as an evolutionary process, in which three different chronologically distinct phases of histological damage are distinguished (Schultz *et al.*, 2009). At the physical examination of the we can notice the presence of tachycardia or arrhythmia, reduction of the first, third and four heart sounds, systolic murmur at the level of the mitral/tricuspid valves, pericardial friction sound (mill wheel), and moist rales in auscultation at the level of the pulmonary bases (Könemann *et al.*, 2020; Padilla-Ortiz and Ibarra, 2018).

The variations of their evolution and prognosis, in the long and short term, are due, in part to clinical polymorphism of this disease and so, can make difficult disease recognition. Scientific interest has focused its attention above all on the need to identify and offer standardized diagnostic and prognostic criteria to clinical practice to improve the clinical management of patients with myocarditis (Dennert *et al.*, 2008). Alongside completely asymptomatic or less symptomatic forms there may in fact be, at the onset, clinical pictures of severe chronic heart failure with possible evolution towards dilated cardiomyopathy, infarct-like chest pain. Furthermore the ECG may be normal but more commonly there are nonspecific changes, can be observed the presence of conduction delay and left bundle branch block (in 20% of cases), diffuse ST segment elevations, acute myocardial infarction with ST segment elevation (myocardial infarction pattern), sinus tachycardia (appears as the most common), several premature ventricular contractions, atrial or ventricular ectopic beats, hypokinetic arrhythmias (atrio-ventricular and sino-atrial blocks) and hyperkinetic both atrial (atrial fibrillation, paroxysmal supraventricular tachycardia) and ventricular (ventricular tachycardias and fibrillation) (Shauer *et al.*, 2013; Santacroce *et al.*, 2018).

In some cases, myocarditis can present as fulminant and be characterized by severe acute heart failure (requiring mechanical ventricular assistance), or by life-threatening arrhythmias,

sustained ventricular tachycardias, ventricular fibrillation, which can clinically be characterized by sudden death. In viral forms, the anamnestic finding of a flu-like syndrome affecting the patient in the days or weeks preceding the onset of symptoms is frequent, but not constant (Tschöpe *et al.*, 2021).

The knowledge of myocarditis expanded thanks to the endomyocardial biopsy *in vivo* diagnosis, and the consequent need to establish standard criteria for histological diagnosis. The introduction of endomyocardial biopsy and molecular techniques has certainly helped to better define the physiopathological bases and identify the histological and immunohistochemical aspects of the inflammatory and autoimmune process, which, in the long term, can lead to dilated cardiomyopathy (probable causal correlation between viral myocarditis and dilated cardiomyopathy (Kearney *et al.*, 2001). In addition, the identification of viral etiological agents, studied in animal models, aspect of the immune-mediated mechanism of histological damage occurs through molecular and immunohistochemical investigations (Tschöpe *et al.*, 2019). Troponin is a valid index for detecting damage to the myocardium. It is noticeable that, troponin T (values > 0.1 ng/mL) had a sensitivity of 53%, a specificity of 94%, a positive predictive value of 93%, and a negative predictive value of 56%. Troponin I was also found to have a sensitive specificity of 34% and 89%. A recent onset of cardiac symptoms (<4 weeks) increases sensitivity to troponin and therefore it is recommended to measure troponin T or I as a routine when clinical myocarditis is suspected (Xu *et al.*, 2013; Lopez-Jimenez *et al.*, 1997; Roldán Torres *et al.*, 2003). Furthermore, another index value together with Troponin would be N-terminal pro b-type natriuretic peptide (NT pro-BNP), which is a biomarker of heart failure, and its high value can be associated with high mortality (Carretta *et al.*, 2021). Furthermore, certain methods on myocardial tissue samples now allow us to obtain a precise quantification of the viral content of endomyocardial samples, using Real time-PCR and the *Southern blot hybridization*. Thanks to these methods it is possible to characterize the replicative activity of the viral genome. The viral persistence of actively replicating viruses is associated with a higher mortality (Ammirati *et al.*, 2021; Hoebeeck *et al.*, 2007). Chest X-ray, may show a normal cardiothoracic index which is often within or increased, findings in the pulmonary parenchyma such as lung congestion and pulmonary edema (Blauwet and Cooper, 2010). In the ultrasound heart exam we can have a view of the anatomical structure (pericardial effusion, dilated heart or sin hypotrophic ventricle and more), functional (valves, etc.), hemodynamics alterations and presence of thrombosis. In detail, the ultrasound findings of myocarditis typically include partial kinetic disturbances, diffuse left ventricular systolic dysfunction, and partial wall thickness swelling due to edema. The last eardrum should be distinguished by a slight diffuse symmetrical increase in wall thickness with normal diastolic function observed in intensely lying individuals. (Carretta *et al.*, 2021; Perera *et al.*, 2014) On the other hand, the presence of diastolic dysfunction with reduced effort (<16%) should lead to suspicion of myocardial involvement (Schannwell *et al.*, 2002). In patients with signs of myocarditis, they must not engage in excessive physical activity or training abstinence for the athletes should be at least six months and

cardiac function follow-up is recommended after this period, which includes biomarkers (troponin, etc.), heart ultrasound, Holter dynamic ECG, electrocardiogram (also during physical stress), and Magnetic resonance imaging (MRI). With the use of MRI can obtain for more detailed structural alterations and has a sensitivity value of 75%-100% with a specificity of 90%. It can be noted that there is a late signaling potential after gadolinium administration and shows at the epicardial level, and subepicardial and subendocardial increase of the uptake contrast predominant in the inferior and lateral wall of the heart (Nadjiri *et al.*, 2019; Friedrich *et al.*, 2009). Finally, scintigraphy radioisotope studies can be performed with gallium 67 (which can detect myocardial inflammation) or Indium-111 antimyosin antibody imaging which can detect a necrotic area of the myocardium (has a sensitivity of 83%, specificity of 53%) (Hung *et al.*, 2007; Kindermann *et al.*, 2012).

#### (b) The bio-molecular pathogenic mechanisms

The virus-induced myocardial damage occurs in three phases. At the beginning (including the first two weeks), the viral infection creates an initial histological damage, often insignificant, determined by the cytopathic effect direct virus, with processes of myo-cytolysis that may eventually assume a predominant role in fulminant myocarditis (Tschöpe *et al.*, 2021; Billingham and Tazelaar, 1986).

The initial inflammatory response of the humoral type is fundamental in the resolution processes of the viral infection. It was shown that, high levels of immune response markers (such as anti-myocardial IgG), in this first phase, they would correlate with a better prognosis. In the second phase (from the second to the seventh week), a host immune reaction mechanism develops: under normal conditions, in this stage, the virus is completely eradicated and cured without any further damage. However, in some individuals the elimination of the virus is not complete and in this case the humoral response of the host results in a persistent inflammatory infiltration of the myocardium, with consequent immune-mediated damage (Tschöpe *et al.*, 2021; Shauer *et al.*, 2013; Maisch, 2019). The hypothesis of the immune-mediated mechanism was supported, in part, by the extreme difficulty in diagnosing an infection in progress (through the search for specific blood antibodies or viral isolation techniques in patients with clinical evidence of myocarditis. In part, the histological finding of the presence, in the weeks following the onset, of a mononuclear cell infiltrate also suggests the pre-eminent role of "cell-mediated" immunity (Schultz *et al.*, 2009; Dennert *et al.*, 2008; Liu *et al.*, 1996).

The virus-induced myocardial damage is therefore determined by both direct and indirect mechanisms. Viral proteases directly change the interconnections between the cytoskeleton and the extracellular matrix, thus determining a reciprocal sliding of the myocytes and thus favoring a ventricular dilation mechanism (Meessen *et al.*, 1975).

Immunological phenomena, on the other hand, can be responsible for indirect myocardial damage, through different mechanisms: production of proinflammatory cytokines, release of cytotoxic substances, such as reactive oxygen species and metal proteases, which determine a structural alteration of the myocardium, thus favoring the infiltration of other immunocompetent elements, thus

exacerbating and amplifying the immune-mediated damage. Finally, in the third phase, a process of chronic inflammatory infiltration of the myocardium develops, associated with fibrosis, cardiac remodeling, hypertrophy, re-induction of the expression of fetal genes, progressive deterioration of ventricular function, with probable evolution towards forms of dilated cardiomyopathy (Fig. 2) (Shauer *et al.*, 2013; Kong *et al.*, 2014).

Therefore, it is essential to consider the persistence of inflammatory infiltration and the important role played in the pathogenesis of virus-induced myocardial damage, by the activation of clones of T lymphocytes, both CD4+ and CD8+ (Thomas and Grisanti, 2020). The activated T lymphocytes, in fact, release a series of inflammatory cytokines (interferon gamma INF $\gamma$ , tumor necrosis factor TNF, chemotactic factor macrophage and interleukins), determining the proliferation and differentiation of effector lymphocytes and B lymphocytes in plasma cells secreting antibodies. The activation of cell mediated immune response is therefore accompanied by a "humoral" immunological response, mediated by autoantibodies (Basso *et al.*, 2013; Thomas and Grisanti, 2020).

The presence of autoantibodies is related to two main mechanisms: release of autoantigens, following cell damage and phenomena of molecular mimicry between myocardiocytes and

non-self-antigens. Circulating autoantibodies directed against mitochondrial antigens, myosin epitopes, M2 receptors and  $\beta 1$  adrenergic receptors have been identified in patients with myocarditis or idiopathic dilated cardiomyopathy (Basso *et al.*, 2013; Wang and Han, 2020). The role of these autoantibodies as factors remains uncertain, causal in the pathogenesis of viral myocarditis, rather than as an "associated epiphénomène", without correlation with the severity of the myocardial inflammatory process. The presence of autoantibodies is more evident especially in the acute initial phase of myocarditis, while the antibody titer progressively decreases in the chronic phase of inflammation and consequent worsening of ventricular function. Furthermore, these autoantibodies have been detected in asymptomatic relatives, many years before echocardiographic abnormalities were found (Corsten *et al.*, 2015). In the light of these latest data, the recent hypothesis of considering these antibodies as early markers of a possible future evolution in cardiomyopathy has emerged. The data on the real clinical importance of the identification of viral sequences with replicative potential also remain controversial: according to some authors, but the topic is controversial, the identification of enteroviral genome, with replication capacity, could have possible therapeutic consequences such as with Interferon (INF)



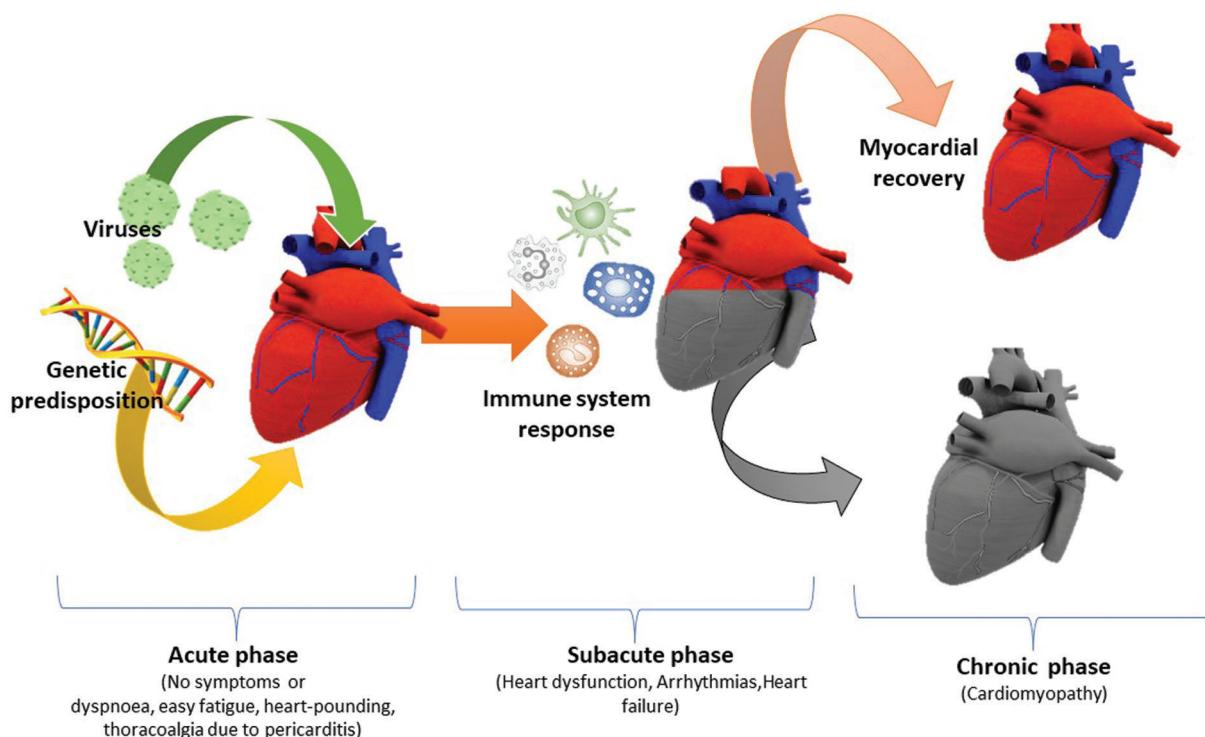

**FIGURE 2.** The natural course evolution of the viral myocarditis. The three phases of the natural history of the viral myocarditis. Viral myocarditis appears to be a multifactorial disease in which several immune mechanisms determine its development and outcome. Given its complex pathogenesis, predisposing factors such as sex and genetic background along with the type of virus trigger the onset of the disease. Therefore, it is more likely that other factors, both endogenous and environmental, are also involved in such a way as to provoke a specific autoimmune process that influences the development of viral infection in myocarditis. Cardiotropic viruses probably act as a primary and "auxiliary" stimulus to the subsequent processes of the immune system, but it varies according to the host. Thus, the pathophysiology of viral myocarditis probably involves the interaction of three factors, viral infection, genetic predisposition, and immune response. The initial invasion of myocardial cells by the virus (acute phase) leads to the mobilization of the immune system, eventually leading to the production of antibodies against the virus. However, these subsequently has a cross-react with myocardial cell antigens and thus cause eventual myocardial damage (subacute phase), leading either to complete healing or to the development of dilated cardiomyopathy (chronic phase). Credits: Original figure by I. A. Charitos.

and normal human immunoglobulin (NHIG) (Katsuragi *et al.*, 1993; Calabrese and Thiene, 2003). Initially, attention was mainly focused on EVs since these represent the most common cause of myocarditis and in recent years, other viral genome sequences have also been identified in patients with pictures of chronic ventricular dysfunction, often referred to a previous myocarditis, or with *de novo* dysfunction, focusing attention on the possible role of the persistence of other viruses such as Human herpesvirus 6 (HHV6), Adenovirus (ADV) and Parvovirus B19 (PB19) (Valiton *et al.*, 2020; Basso *et al.*, 2013; Kühl *et al.*, 2005). The relative frequency of these viruses in biopsies performed on different groups of patients in different studies, is extremely variable. Multiple factors can determine these differences: age, ethnic group, geographical implications in the epidemiology of viral infections, time elapsed between the onset of symptoms and the execution of the biopsy and number of biopsy samples subjected to PCR investigation. There is a lack of data regarding the natural history of certain infectious processes sustained by these viruses and the respective prevalence of viral persistence in these patient groups (Valiton *et al.*, 2020; Maisch *et al.*, 2005).

#### SARS-CoV-2 infection and heart-induce injury

##### a) Pathophysiological aspects

The most common clinical symptoms for SARS-CoV-2 infection are in the respiratory tract, but in some patients the symptoms of the cardiovascular system are prominent. These patients usually have a severe underlying heart problem and heart damage can be disproportionately greater than lung damage and manifest as acute coronary syndrome or acute myopericarditis or acute heart failure. Usually, patients with pre-existing cardiac insufficiency are likely to be at increased risk in prolonged hospitalization especially in the ICU and undergoing intubation and mechanical ventilation (Basu-Ray *et al.*, 2021). To date, epidemiological data on cardiac involvement in the form of cardiomyopathy during SARS-CoV-2 infection are still evolving. These patients may have biomarkers of cardiac necrosis (troponins) and/or natriuretic peptides (BNP and NT-proBNP) elevated (have worse prognosis), reduced ScVO<sub>2</sub> and cardiogenic shock (responsible for patient's mortality). Therefore, in the case of elevated troponin levels, mortality increases in the absence of known heart disease, while with patients already suffering from heart it can rise. It was noted instead that patients with negative troponin had a mortality rate lower regardless of the presence or absence of pre-existing cardiovascular diseases (Khan *et al.*, 2021). The mechanisms leading to an increase in troponin levels are associated with direct myocardial ischemia of the virus, and the abnormal inflammatory response of the myocytes against the virus with hypotension and/or myocardocytes damage. Finally, it is important to note that evidence of cardiac involvement may be even in the absence of significant lung disease suggesting that pure cardiac involvement is low. In these cases, the increased severity/mortality is likely to be associated with the use of angiotensin converting enzyme inhibitors or angiotensin-II receptor blockers (Tersalvi *et al.*, 2020; Babapoor-Farrokhan *et al.*, 2020).

##### b) Bio-molecular dynamics

ACE2 plays a dominant role in the cardiovascular and immune systems. On the one hand it is involved in normal heart function and on the other hand in the development of certain pathologies such as hypertension and diabetes. This enzyme is the key mediator of the receptor for the action of several Coronaviruses, as it had also been for SARS-CoV-2. The virus besieges the alveolar epithelial (direct damage), causing respiratory symptoms. These symptoms appear to be more pronounced in patients with pre-existing heart problems and may be associated with overexpression of the ACE2 enzyme in these patients (Gheblawi *et al.*, 2020; Santacroce *et al.*, 2021).

This has led to skepticism about continuing treatment of chronic heart failure with renin-angiotensin system inhibitors in patients with SARS-CoV-2 infection (Perrotta *et al.*, 2020). It has therefore become apparent that treatment with ACEs/ARB should be continued normally, as the benefit of continuing treatment is likely to be greater than the risk of SARS-CoV-2 infection. COVID-19 is directly and indirectly involved in cardiac damage and therefore the compromise of its electrophysiological function be mediated by three distinct mechanisms of action (Yehualashet and Belachew, 2020; Gathiram *et al.*, 2021). The indirect damage it starts from the excessive systemic inflammatory hyperreaction (abnormal cytokine release) overcomes myocardial contractility and leads to cardiomyopathy (clinically also present) or deregulation of pre-existing heart failure. However, this mechanism is also found in other inflammatory pathological conditions (such as septic patient), where the excessive release of interleukin IL-1 $\beta$ /β and TNFα leads to a direct suppressive effect on the myocardial fiber. Another cause of the indirect damage is that the ACE2 receptor-lead to microangiopathy through the endothelial dysfunction and tissue ischemia, resulting in an increased incidence of dysfunction and arrhythmogenesis (Fig. 3) (Trentadue *et al.*, 2012; Iwasaki *et al.*, 2021; Balzanelli *et al.*, 2021; Charitos *et al.*, 2019; Caramaschi *et al.*, 2021).



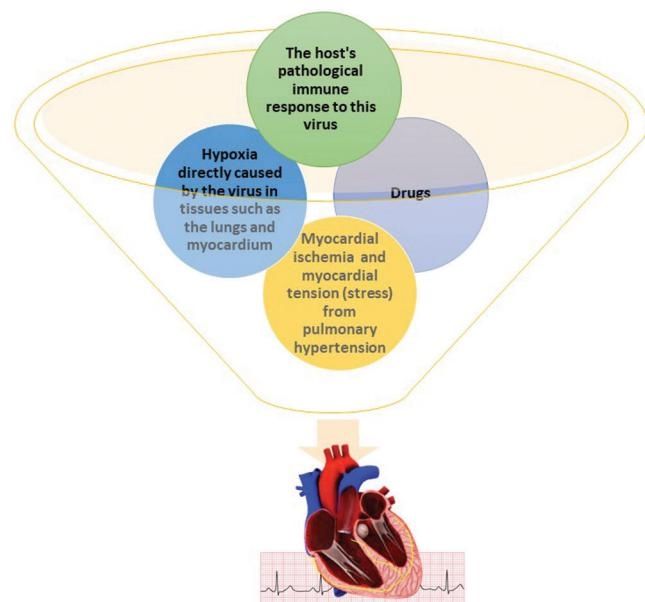

**FIGURE 3.** Hypothesis of the pathophysiological mechanisms of arrhythmogenesis in COVID-19 patients. Credits: Original figure by I. A. Charitos.

The most common arrhythmias noticed are bradyarrhythmias, atrial fibrillation, atrial flutter, torsade de pointes ventricular tachycardia, ventricular fibrillation. Furthermore, drugs medications that are QTc prolonging, such as hydroxychloroquine or azithromycin, antiretroviral protease inhibitors (ritonavir, lopinavir), and other that can lead to ventricular arrhythmias and torsade de pointes. The direct damage that the virus carries out in the myocardium with SARS-CoV-2 direct myocardial infarction, resulting in acute immune response and onset of myocarditis. In addition, autopsy studies of patients who died from SARS-CoV-2 infection showed the presence of SARS-CoV-2 genetic material in the myocardium in nearly two-thirds of the deceased. Therefore, although the predominant injury is caused by widespread inflammation in the context of SARS-CoV-2 infection, direct damage to the heart by the virus itself is not excluded (Caramaschi *et al.*, 2021; di Domenico *et al.*, 2021a). Thus, the infection can deregulate heart failure in patients who are already present or exacerbate pre-existing mild cardiac dysfunction that was asymptomatic and thus lead to long-term complications. Due to myocardial expression of the SARS-CoV-2 ACE2 receptor leads to myocardial involvement. Indeed, for patients with heart failure but with preserved ejection fraction they are included in the vulnerable population, since in case of SARS-CoV-2 infection and development of SARS-CoV-2 infection they have a particularly increased risk of complications and mortality (Fig. 4) (Charitos *et al.*, 2019; Dal Ferro *et al.*, 2021; Lazzerini *et al.*, 2020).

The inflammation of the myocardium both from the storm of cytokines and the virus itself (through the intestinal edema which leads to fibrosis), causes an electrophysiological and structural alteration to the conduction system. This

condition over time leads to an altered intercellular coupling, an irregular flow of  $\text{Ca}^{2+}$ , the downregulation of the  $\text{K}^+$  channels so, causing anomalies of repolarization, conduction and action potential. This can lead to tachyarrhythmias (atrial fibrillation, atrial flutter, atrial tachycardia, sinus and ventricular tachycardia) and/or bradyarrhythmia (atrioventricular nodal block, sinus bradycardia and sinus node dysfunction) (Carretta *et al.*, 2021; di Domenico *et al.*, 2021b).

The underlying mechanisms of heart failure with or not preserved ejection fraction (HFPEF), beyond systemic inflammation combined with low oxygen levels leads to tissue and endothelium lesions which aggravate thrombosis phenomena. However, it has been noted that both in myocardial cells and in monocyte-derived macrophages, ACE2 is overexpressed, and this has the effect of reducing the production of cytokines (mainly chemotactic protein-1) caused by Ang II (Santacroce *et al.*, 2020b). Therefore, to this hypothesis we must also add the damage previously to the lungs or/and heart and the intake of some arrhythmogenic drugs (such as antidepressants, certain antibiotics, diuretics to others). Finally, it can also be the hospitalization environment such as Intensive Care Unit (ICU) and mechanical ventilation as a concomitant (Santacroce *et al.*, 2021; Carretta *et al.*, 2021). In SARS-CoV-2 infection, reduced ACE2 expression in myocardial infarcts is likely to contribute to cardiac dysfunction in multi-organ failure and macrophage disturbance is involved in the cytokine storm. ACE/Ang II with simultaneous delay of the ACE2/Ang 1-7 axis (Caramaschi *et al.*, 2021). In addition, hypokalemia was a consistent finding in patients with hypertension, which would support the theory of an imbalance between the hypertensive component of Ang II-Aldosterone, with a concomitant delay of the



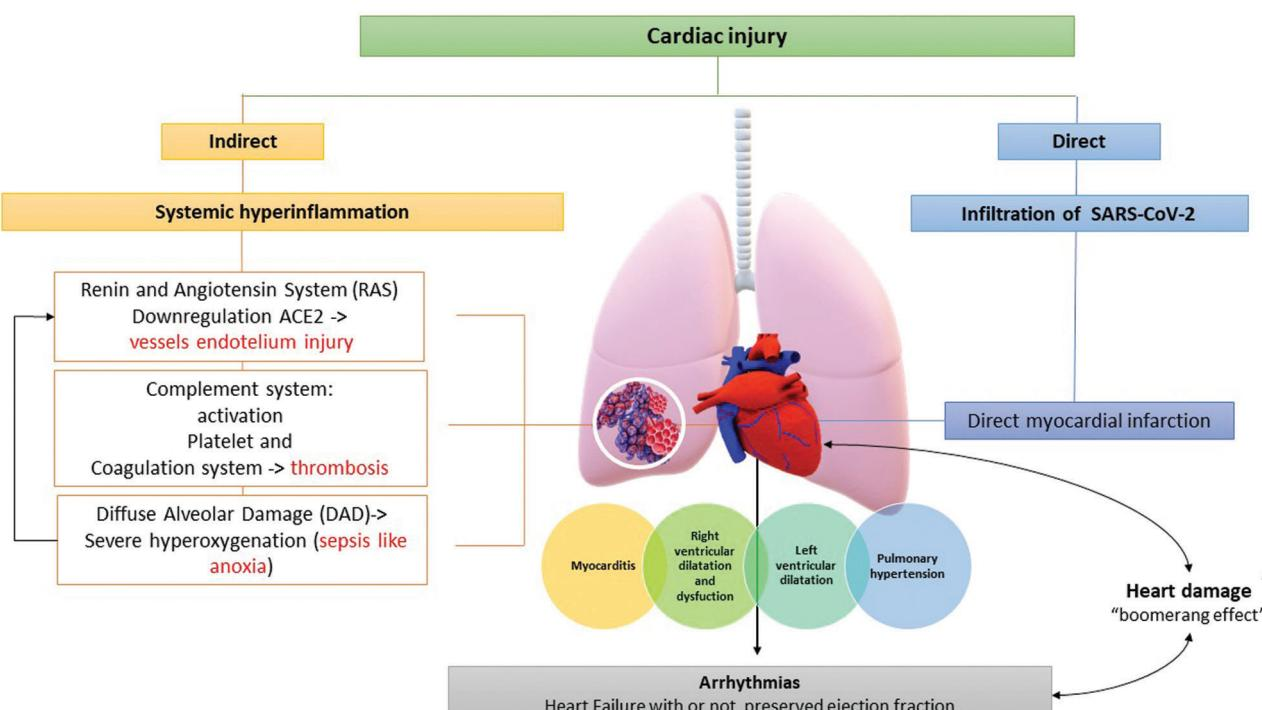

**FIGURE 4.** The pathogenesis damage of the healthy heart and the arrhythmic manifestations hypothesis from COVID-19. Credits: Original figure by I. A. Charitos.

"hypotensive" component Ang II-NO10. Indeed, they have emerged to date as the most common comorbidities in people with SARS-CoV-2 infection (they are also more unfavorable prognostic factors for the outcome of the disease), the therapeutic use of converting enzyme inhibitors and receptor inhibitors angiotensin, hypertension, cardiovascular disease and diabetes mellitus. Thus, the likelihood of requiring intensive care and mechanical respiratory support, or the death of the patient with these comorbidities is sometimes higher (Liu *et al.*, 2021; Freaney *et al.*, 2020; Brojakowska *et al.*, 2020; Cantore and Ballini, 2020; Schirinzi *et al.*, 2020).

## Conclusions

Understanding the pathophysiological mechanisms of viral myocarditis, and especially in the current pandemic from the SARS-CoV-2 virus, is extremely important for a timely and effective treatment of patients with or without pre-existing heart disease, to reduce the morbidity and mortality of this disease. Thus, we can avoid making diagnostic errors to avoid organ damage (such as myocardial infarction and heart failure). SARS-CoV-2 infection is triggered by binding of the SARS-CoV-2 virus head to angiotensin-2 converting enzyme (ACE2), a membrane-bound aminopeptidase of various cells, which is highly expressed in the heart and in the lungs. SARS-CoV-2 infection can cause damage to the myocardium directly or indirectly. Until now, the Published studies have shown myocardial infarction with increased biochemical markers in many patients. In addition, the study of heart function with ultrasound more often detects dilation and dysfunction of the right abdomen, as well as disturbances in the relaxation process (diastolic function) of the left ventricle. The increased risk of complications in patients with heart failure imposes the high suspicion rate of myocardial damage both in those with established heart disease and in those with risk factors for heart failure (diabetes, obesity, etc.). Early diagnosis using cardiac biomarkers, ECG, and ultrasound of the heart is important for locating arrhythmias, exacerbating pre-existing heart disease, and early diagnosis of myocardial infarction. The value of heart-focused diagnostic tests has both a prognostic role and a value in the long-term follow-up of any complications. In conclusion, SARS-CoV-2 infection can worsen and/or cause heart failure relapses through both direct and indirect heart damage. Due to the increased risk of fatal complications, it is imperative to be vigilant for early recognition of these, to take personal protective measures on the part of patients and regular communication with the doctor so as not to neglect the treatment of the underlying disease.

**Availability of Data and Materials:** All data generated or analyzed during this study are included in this published article (and its supplementary information files).

**Author Contribution:** The authors confirm contribution to the paper as follows: study conception and design: all the authors; data collection: all the authors; analysis and interpretation of results: all the authors; draft manuscript preparation: I.A.C., L.S., A.B., and M.B. Conceptualization

and final validation: A.B., I.A.C. and L.S. Finally D.C. and M.D.D. equally contributed as co-first authors and I.A.C. and L.S. as co-last authors. All authors reviewed the results and approved the final version of the manuscript.

**Funding Statement:** The authors received no specific funding for this study.

**Conflicts of Interest:** The authors declare that they have no conflicts of interest to report regarding the present study.

## References

- Alhogbani T (2016). Acute myocarditis associated with novel Middle East respiratory syndrome coronavirus. *Annals of Saudi Medicine* **36**: 78–80. DOI 10.5144/0256-4947.2016.78.
- Ammirati E, Veronese G, Bottioli M, Wang DW, Cipriani M *et al.* (2021). Update on acute myocarditis. *Trends in Cardiovascular Medicine* **31**: 370–379. DOI 10.1016/j.tcm.2020.05.008.
- Babapoor-Farrokhran S, Rasekhi RT, Gill D, Babapoor S, Amanullah A (2020). Arrhythmia in COVID-19. *SN Comprehensive Clinical Medicine* **4**: 1–6. DOI 10.1007/s42399-020-00454-2. Epub ahead of print.
- Balzanelli MG, Distratis P, Aityan SK, Amatulli F, Catucci O *et al.* (2021). An alternative "Trojan Horse" hypothesis for COVID-19: Immune deficiency of IL-10 and SARS-CoV-2 biology. *Endocrine, Metabolic & Immune Disorders*. DOI 10.2174/1871530321666210127141945. Online ahead of print.
- Basso C, Calabrese F, Angelini A, Carturan E, Thiene G (2013). Classification and histological, immunohistochemical, and molecular diagnosis of inflammatory myocardial disease. *Heart Failure Reviews* **18**: 673–681. DOI 10.1007/s10741-012-9355-6.
- Basu-Ray I, Almaddah NK, Adeboye A, Soos MP (2021). *Cardiac Manifestations of Coronavirus (COVID-19)*. Treasure Island (FL): StatPearls Publishing.
- Blauwet LA, Cooper LT (2010). Myocarditis. *Progress in Cardiovascular Diseases* **52**: 274–288. DOI 10.1016/j.pcad.2009.11.006.
- Bracamonte-Baran W, Čiháková D (2017). Cardiac autoimmunity: Myocarditis. *Advances in Experimental Medicine and Biology* **1003**: 187–221. DOI 10.1007/978-3-319-57613-8.
- Billingham ME, Tazelaar HD (1986). The morphological progression of viral myocarditis. *Postgraduate Medical Journal* **62**: 581–584. DOI 10.1136/pgmj.62.728.581.
- Brojakowska A, Narula J, Shimony R, Bander J (2020). Clinical implications of SARS-CoV-2 interaction with renin angiotensin system: JACC review topic of the week. *Journal of the American College of Cardiology* **75**: 3085–3095. DOI 10.1016/j.jacc.2020.04.028.
- Calabrese F, Thiene G (2003). Myocarditis and inflammatory cardiomyopathy: Microbiological and molecular biological aspects. *Cardiovascular Research Journal* **60**: 11–25. DOI 10.1016/S0008-6363(03)00475-9.
- Charitos IA, Topi S, Castellaneta F, D'Agostino D (2019). Current issues and perspectives in patients with possible sepsis at emergency departments. *Antibiotics* **8**: 56. DOI 10.3390/antibiotics8020056.
- Charitos IA, Ballini A, Bottalico L, Cantore S, Passarelli PC *et al.* (2020). Special features of SARS-CoV-2 in daily practice. *World Journal of Clinical Cases* **26**: 3920–3933. DOI 10.12998/wjcc.v8.i18.3920.
- Cantore S, Ballini A (2020). Coronavirus disease 2019 (COVID-19) pandemic burst and its relevant consequences in dental

- practice. *Open Dentistry Journal* **14**: 111–112. DOI 10.2174/1874210602014010111.
- Caramaschi S, Kapp ME, Miller SE, Eisenberg R, Johnson J et al. (2021). Histopathological findings and clinicopathologic correlation in COVID-19: A systematic review. *Modern Pathology* **34**: 1614–1633. DOI 10.1038/s41379-021-00814-w.
- Carretta DM, Silva AM, D'Agostino D, Topi S, Lovero R et al. (2021). Cardiac involvement in COVID-19 patients: A contemporary review. *Infectious Disease Reports* **13**: 494–517. DOI 10.3390/idr13020048.
- Corsten MF, Heggermont W, Papageorgiou AP, Deckx S, Tijssma A et al. (2015). The microRNA-221/222 cluster balances the antiviral and inflammatory response in viral myocarditis. *European Heart Journal* **36**: 2909–2919. DOI 10.1093/eurheartj/ehv321.
- Dal Ferro M, Bussani R, Paldino A, Nuzzi V, Collesi C et al. (2021). SARS-CoV-2, myocardial injury and inflammation: Insights from a large clinical and autopsy study. *Clinical Research in Cardiology* **110**: 1822–1831. DOI 10.1007/s00392-021-01910-2.
- Dennert R, Crijns HJ, Heymans S (2008). Acute viral myocarditis. *European Society of Cardiology Journal* **29**: 2073–2082. DOI 10.1093/eurheartj/ehn296.
- di Domenico M, de Rosa A, Boccellino M (2021a). Detection of SARS-CoV-2 proteins using an ELISA test. *Diagnostics* **11**: 698. DOI 10.3390/diagnostics11040698.
- di Domenico M, de Rosa A, Di Gaudio F, Internicola P, Bettini C et al. (2021b). Diagnostic accuracy of a new antigen test for SARS-CoV-2 detection. *International Journal of Environmental Research and Public Health* **18**: 6310. DOI 10.3390/ijerph18126310.
- Freaney PM, Shah SJ, Khan SS (2020). COVID-19 and heart failure with preserved ejection fraction. *JAMA* **324**: 1499–1500. DOI 10.1001/jama.2020.17445.
- Friedrich MG, Sechtem U, Schulz-Menger J, Holmvang G, Alakija P et al. (2009). International consensus group on cardiovascular magnetic resonance in myocarditis. Cardiovascular magnetic resonance in myocarditis: A JACC white paper. *Journals of the American College of Cardiology* **53**: 1475–1487. DOI 10.1016/j.jacc.2009.02.007.
- Gathiram P, Mackraj I, Moodley J (2021). The renin-angiotensin system, hypertension, and SARS-CoV-2 infection: A review. *Current Hypertension Reports* **23**: 17. DOI 10.1007/s11906-021-01134-9.
- Gheblawi M, Wang K, Viveiros A, Nguyen Q, Zhong JC et al. (2020). Angiotensin-converting enzyme 2: SARS-CoV-2 receptor and regulator of the renin-angiotensin system: Celebrating the 20th anniversary of the discovery of ACE2. *Circulation Research* **126**: 1456–1474. DOI 10.1161/CIRCRESAHA.120.317015.
- Hoebeeck J, Speleman F, Vandesompele J (2007). Real-time quantitative PCR as an alternative to Southern blot or fluorescence *in situ* hybridization for detection of gene copy number changes. *Methods in Molecular Biology* **353**: 205–226. DOI 10.1385/1597452297.
- Ho JS, Sia CH, Chan MY, Lin W, Wong RC (2020). Coronavirus-induced myocarditis: A meta-summary of cases. *Heart & Lung* **49**: 681–685. DOI 10.1016/j.hrtlng.2020.08.013.
- Hung MY, Hung MJ, Cheng CW (2007). Use of gallium 67 scintigraphy to differentiate acute myocarditis from acute myocardial infarction. *Texas Heart Institute Journal* **34**: 305–309.
- Iwasaki M, Saito J, Zhao H, Sakamoto A, Hirota K et al. (2021). Inflammation triggered by SARS-CoV-2 and ACE2 augment drives multiple organ failure of severe COVID-19: Molecular mechanisms and implications. *Inflammation* **44**: 13–34. DOI 10.1007/s10753-020-01337-3.
- Kang M, An J (2021). *Viral Myocarditis*. Treasure Island (FL): StatPearls Publishing. <https://www.ncbi.nlm.nih.gov/books/NBK459259/>.
- Katsuragi M, Yutani C, Mukai T, Arai Y, Imakita M et al. (1993). Detection of enteroviral genome and its significance in cardiomyopathy. *Cardiology* **83**: 4–13. DOI 10.1159/000175941.
- Kearney MT, Cotton JM, Richardson PJ, Shah AM (2001). Viral myocarditis and dilated cardiomyopathy: Mechanisms, manifestations, and management. *Postgraduate Medical Journal* **77**: 4–10. DOI 10.1136/pmj.77.903.4.
- Khan S, Rasool ST, Ahmed SI (2021). Role of cardiac biomarkers in COVID-19: What recent investigations tell us? *Current Problems in Cardiology* **46**: 100842. DOI 10.1016/j.cpcardiol.2021.100842.
- Kindermann I, Barth C, Mahfoud F, Ukena C, Lenski M et al. (2012). Update on myocarditis. *Journal of the American College of Cardiology* **59**: 779–792. DOI 10.1016/j.jacc.2011.09.074.
- Könemann S, Beug D, Dörr M, Felix SB (2020). Update myokarditis [Update Myocarditis]. *Deutsche Medizinische Wochenschr* **145**: 166–170. DOI 10.1055/a-1000-6968.
- Kong P, Christia P, Frangogiannis NG (2014). The pathogenesis of cardiac fibrosis. *Cellular and Molecular Life Science* **71**: 549–574. DOI 10.1007/s0018-013-1349-6.
- Kühl U, Pauschinger M, Noutsias M, Seeberg B, Bock T et al. (2005). High prevalence of viral genomes and multiple viral infections in the myocardium of adults with. *Circulation* **111**: 887–893. DOI 10.1161/01.CIR.0000155616.07901.35.
- Krejci J, Mlejnek D, Sochorova D, Nemec P (2016). Inflammatory cardiomyopathy: A current view on the pathophysiology, diagnosis, and treatment. *BioMed Research International Publishes* **2016**: 4087632–4087611. DOI 10.1155/2016/4087632.
- Lazzerini PE, Boutjdir M, Capecchi PL (2020). COVID-19, arrhythmic risk, and inflammation: Mind the gap! *Circulation* **142**: 7–9. DOI 10.1161/CIRCULATIONAHA.120.047293.
- Lopez-Jimenez F, Goldman L, Sacks DB, Thomas EJ, Johnson PA et al. (1997). Prognostic value of cardiac troponin T after noncardiac surgery: 6-month follow-up data. *Journals of the American College of Cardiology* **29**: 1241–1245. DOI 10.1016/S0735-1097(97)82754-4.
- Lovreglio P, Bukvic N, Fustinoni S, Ballini A, Drago I et al. (2006). Lack of genotoxic effect in workers exposed to very low doses of 1,3-butadiene. *Archives of Toxicology* **80**: 378–381. DOI 10.1007/s00204-005-0046-0.
- Liu P, Martino T, Opavsky MA, Penninger J (1996). Viral myocarditis: Balance between viral infection and immune response. *Canadian Journal of Cardiology* **12**: 935–943.
- Liu J, Deswal A, Khalid U (2021). COVID-19 myocarditis and long-term heart failure sequelae. *Current Opinion in Cardiology* **36**: 234–240. DOI 10.1097/HCO.0000000000000832.
- Maisch B (2019). Cardio-immunology of myocarditis: Focus on immune mechanisms and treatment options. *Frontiers in Cardiovascular Medicine* **6**: 48. DOI 10.3389/fcvm.2019.00048.
- Maisch B, Richter A, Sandmöller A, Portig I, Pankweitz S (2005). BMBF-heart failure network. inflammatory dilated cardiomyopathy (DCMI). *Herz Kardiovaskuläre Erkrankungen* **30**: 535–544. DOI 10.1007/s00059-005-2730-5.
- Meessen H, Müntefering H, Schmidt WA, Müller-Ruchholz ER, Keeker WR (1975). Virus-induced damage of the

- myocardial cell. *Recent Advances in Studies on Cardiac Structure and Metabolism* **6**: 525–533.
- Nadjiri J, Zaschka AL, Straeter AS, Sauter A, Englmaier M et al. (2019). Evaluation of a shortened cardiac MRI protocol for left ventricular examinations: Diagnostic performance of T1-mapping and myocardial function analysis. *BMC Medical Imaging* **19**: 57. DOI 10.1186/s12880-019-0358-9.
- Olson KR (2018). *Poisoning & Drug Overdose* (7th Edition). McGraw-Hill Education.
- Padilla-Ortiz AL, Ibarra D (2018). Lung and heart sounds analysis: State-of-the-art and future trends. *Critical Reviews™ in Biomedical Engineering* **46**: 33–52. DOI 10.1615/CritRevBiomedEng.2018025112.
- Pandey S, Rajasurya V (2021). *Nonviral Myocarditis*. Treasure Island (FL): StatPearls Publishing. <https://www.ncbi.nlm.nih.gov/books/NBK536928/>.
- Pennisi L, Lepore A, Gagliano-Candela R, Santacroce L, Charitos IA (2020). A report on mushrooms poisonings in 2018 at the Apulian regional poison center: Mushrooms poisonings in 2018. *Open Access Macedonian Journal of Medical Sciences* **8**: 616–622.
- Perrotta F, Matera MG, Cazzola M, Bianco A (2020). Severe respiratory SARS-CoV2 infection: Does ACE2 receptor matter? *Respiratory Medicine* **168**: 105996. DOI 10.1016/j.rmed.2020.105996.
- Perera P, Lobo V, Williams SR, Gharahbaghian L (2014). Cardiac echocardiography. *Critical Care Clinics* **30**: 47–92. DOI 10.1016/j.ccc.2013.08.003.
- Roldán Torres I, Baello Monge P, Sevilla Toral B, Salvador Sanz A, Salim Martínez M et al. (2003). Valor pronóstico de la troponina T en pacientes hospitalizados con angina o infarto sin elevación del segmento ST [Prognostic value of troponin T in hospitalized patients with angina or non-ST-segment elevation myocardial infarction]. *Revista Española de Cardiología* **56**: 35–42. DOI 10.1016/S0300-8932(03)76819-5.
- Santacroce L, Charitos IA, Del Prete R (2020a). COVID-19 in Italy: An overview from the first case to date. *Electronic Journal of General Medicine* **17**: em235. DOI 10.29333/ejgm/7926.
- Santacroce L, Charitos IA, Ballini A, Inchegolo F, Luperto P et al. (2020b). The human respiratory system and its microbiome at a glimpse 2020b. *Biology* **1**: E318. DOI 10.3390/biology9100318.
- Santacroce L, Charitos IA, Carretta DM, de Nitto E, Lovero R (2021). The human coronaviruses (HCoVs) and the molecular mechanisms of SARS-CoV-2 infection. *Journal of Molecular Medicine* **99**: 93–106. DOI 10.1007/s00109-020-02012-8.
- Santacroce L, D'agostino D, Charitos IA, Bottalico L, Ballini A (2018). A short review about electrophysiology and bioimpedance: History and perspectives. *Indian Journal of Public Health Research & Development* **9**: 577–591. DOI 10.5958/0976-5506.2018.01521.8.
- Schannwell CM, Schneppenheim M, Perings S, Plehn G, Strauer BE (2002). Left ventricular diastolic dysfunction as an early manifestation of diabetic cardiomyopathy. *Cardiology* **98**: 33–39. DOI 10.1159/000064682.
- Schirinzi A, Cazzolla AP, Lovero R, Lo Muzio L, Testa NF et al. (2020). New insights in laboratory testing for COVID-19 patients: Looking for the role and predictive value of human epididymis secretory protein 4 (HE4) and the innate immunity of the oral cavity and respiratory tract. *Microorganisms* **8**: 1718. DOI 10.3390/microorganisms8111718.
- Schultz JC, Hilliard AA, Cooper LT Jr, Rihal CS (2009). Diagnosis and treatment of viral myocarditis. *Mayo Clinic Proceedings* **84**: 1001–1009. DOI 10.1016/S0025-6196(11)60670-8.
- Shauer A, Gotsman I, Keren A, Zwas DR, Hellman Y et al. (2013). Acute viral myocarditis: Current concepts in diagnosis and treatment. *Israel Medical Association Journal* **15**: 180–185.
- Siripanthong B, Nazarian S, Muser D, Deo R, Santangeli P, Khanji MY, Cooper LT Jr, Chahal CAA (2020). Recognizing COVID-19-related myocarditis: The possible pathophysiology and proposed guideline for diagnosis and management. *Heart Rhythm* **17**: 1463–1471. DOI 10.1016/j.hrthm.2020.05.001.
- Tersalvi G, Vicenzi M, Calabretta D, Biasco L, Pedrazzini G et al. (2020). Elevated troponin in patients with coronavirus disease 2019: Possible mechanisms. *Journal of Cardiac Failure* **26**: 470–475. DOI 10.1016/j.cardfail.2020.04.009.
- Thomas TP, Grisanti LA (2020). The dynamic interplay between cardiac inflammation and fibrosis. *Frontiers in Physiology* **11**: 529075. DOI 10.3389/fphys.2020.529075.
- Tschöpe C, Ammirati E, Bozkurt B, Caforio ALP, Cooper LT et al. (2019). Management of myocarditis-related cardiomyopathy in adults. *Circulation Research* **124**: 1568–1583. DOI 10.1161/CIRCRESAHA.118.313578.
- Tschöpe C, Ammirati E, Bozkurt B, Caforio ALP, Cooper LT et al. (2021). Myocarditis and inflammatory cardiomyopathy: Current evidence and future directions. *Nature Reviews Cardiology* **18**: 169–193. DOI 10.1038/s41569-020-00435-x.
- Trentadue R, Fiore F, Massaro F, Papa F, Iuso A et al. (2012). Induction of mitochondrial dysfunction and oxidative stress in human fibroblast cultures exposed to serum from septic patients. *Life Sciences* **91**: 237–243. DOI 10.1016/j.lfs.2012.06.041.
- Valiton V, Carballo D, Seebach JD, Meyer P (2020). La myocardite en 2020 [Myocarditis in 2020]. *Revue Médicale Suisse* **16**: 1133–1139.
- Wang J, Han B (2020). Dysregulated CD4+ T Cells and microRNAs in Myocarditis. *Frontiers in Immunology* **11**: 539. DOI 10.3389/fimmu.2020.00539.
- WHO (2021). Coronavirus (COVID-19) dashboard overview. <https://covid19.who.int/>.
- Xu RY, Zhu XF, Yang Y, Ye P (2013). High-sensitive cardiac troponin T. *Journal of Geriatric Cardiology* **10**: 102–109. DOI 10.3969/j.issn.1671-5411.2013.01.015.
- Yehualashet AS, Belachew TF (2020). ACEIs and ARBs and their correlation with COVID-19: A Review. *Infection and Drug Resistance* **13**: 3217–3224.