

A comparative pattern of lectin-binding in the endometrial glands of the uterus and placenta of healthy buffaloes and bovines at early gestation

SERGIO GASTÓN CASPE¹; JOSÉ LUIS KONRAD²; DADIN PRANDO MOORE³; JUAN MANUEL SALA¹; LILIAN LISCHINSKY³; CARLOS MANUEL CAMPERO³; CLAUDIO GUSTAVO BARBEITO^{4,*}

¹ Laboratory of Pathology, Experimental Station Mercedes, Instituto Nacional de Tecnología Agropecuaria, Corrientes, 3470, Argentina

² Laboratory of Theriogenology, School of Veterinary Sciences, Universidad Nacional del Nordeste, Corrientes, W3402BKG, Argentina

³ Animal Health Group, Experimental Station Balcarce, Instituto Nacional de Tecnología Agropecuaria, Balcarce, B7620EMA, Argentina

⁴ Laboratory of Histology and Embryology, School of Veterinary Sciences, Universidad Nacional de La Plata, La Plata, 1900, Argentina

Key words: Lectin-histochemistry, Water buffalo, Placenta, Glycosylation pattern

Abstract: Water buffalo (*Bubalus bubalis*) and domestic cattle (*Bos taurus*) are closely related species. However, embryo transfer interspecies has been attempted without any success. The failure in hybrid embryo-implantation is associated with the glycode in the maternal-fetal interface. Glycosylation patterns have been studied in different species of ruminants; however, in *B. bubalis*, only the binucleated cells (BNC) have been analyzed. This glycode is essential for a successful embryo-implantation and can be defined by Lectin-Histochemistry (LHC). The aim of this study is to compare the glycosylation pattern of placenta and uterus in water buffaloes and cattle by LHC. Tissue samples of placenta and uterus from pregnant Mediterranean female water buffaloes (Buf1) and Angus cows (Bov1) were analyzed. All animals were euthanized at 98 days of gestation. LHC was carried out using twelve lectins (Con A, LCA, PSA, sWGA, PHA-e, SBA, UEA-1, WGA, RCA-1, PNA, DBA, BSA-1). The intensity of lectin binding was semi-quantitatively scored using a scale of 0 (negative) to 3 (strongly positive). Difference between species was found in trophoblast layer by PSA, SWGA, PNA and BSA-1, in BNC, and in the mononuclear cells by LCA, PSA, PHA-e, DBA, BSA-1, PNA. *In utero*, differences in the apical cellular membrane and the secretion of glands were identified by DBA and RCA-1, and in the cytoplasm of those glandular epithelial cells by PHA-e, BSA-1, WGA, and SBA. In both species, BNC presented a strong positive reaction with DBA and SBA, a moderate response by LCA, PHA-e, BSA-1 and PNA lectin, and a low reaction by PSA, UEA-1, SWGA, WGA, Con A and RCA-1. The results found in this study suggest that although both species are closely related, glycosylation patterns in the placenta and uterus are different, thus providing a possible reason for embryo transfer not being possible between these species.

Introduction

Water buffalo (*Bubalus bubalis*) is a species of high importance in beef and milk production due to their better adaption to hot and humid climate than bovines (*Bos taurus*) and their ability to live and to fatten in marshes and rivers with a poor quality of forage (Konrad *et al.*, 2012). Bovines and water buffaloes have a close phylogenetic relationship but cannot interbreed. There are several differences, such as karyotype (2n:50 in *B. bubalis* and 2n:60

in *B. taurus*) or the length of gestation, which is approximately 3–4 weeks longer in buffaloes than in bovines (Schmidt *et al.*, 2006). However, the placenta in both species is syneplithiochorial. This kind of placenta is characterized by the fusion of maternal endometrial cells and fetal trophoblast in the placentome, but remaining large zones of simple apposition in the intercotyledonary areas of the mature placenta (Wooding, 1992; Wooding and Burton, 2008). Macroscopically, both species present similar features (Schmidt *et al.*, 2006) such as to be polycotyledonary, with a similar number of placentomes (92–150 in water buffaloes and 80–140 in cattle), and sharing antigens, which allows that antisera raised against bovine BNC proteins react with buffalo binucleated cells (BNC). As a result of the similarities in the placentation with cattle and the ability to

*Address correspondence to: Claudio Gustavo Barbeito, barbeito@fcv.unlp.edu.ar

Received: 21 March 2020; Accepted: 02 November 2020



adapt to harsh climates, water buffalo was evaluated as a possible receptor of pure-bred and high-value cattle embryos in wet tropical and subtropical regions, where *B. taurus* presents difficulties of adaptation. However, all attempts were unsuccessful (Drost et al., 1986). According to Jones and Aplin (2009), glycan expression in the tissue layers may be one of the factors that prevent interbreeding between species because the maternofetal compatibility of the glycode is essential for the embryonic implantation. The interaction between the trophoblast and endometrial cells depends on a specific glycode, and the lack of complementarity between them could cause failures in the embryo-implantation in some hybrid species (Jones and Aplin, 2009; Wu et al., 2016). On the other hand, the successful implantation of the hybrid embryo seems to be related to a similar glycosylation pattern between species increasing the chances of implantation whether the implanting embryo has outer trophoblast cells from the recipient species (Jones and Aplin, 2009). Some hybrids such as the mule, resulting from crossbreeding between the horse (*Equus caballus*) and the donkey (*Equus asinus*) have been produced for centuries, but others were created more recently like intergenic chimeras such as between sheep (*Ovis aries*) and goat (*Capra hircus*) (Fehilly et al., 1984), or interspecies chimeras in murine species, such as *Mus musculus* and *Mus caroli* (Rossant et al., 1983). There are also some hybrids between bovine species, such as *Bos indicus* (Williams et al., 1990) or *Bison bison* (Jainudeen and Hafez, 2000) with *B. taurus*. However, although hybrid embryos between *B. taurus* and *B. bubalis* were produced *in vitro* (Kochhar et al., 2002), neither insemination nor embryo transference resulted in viable pregnancies (Drost et al., 1986; Patil and Totey, 2003).

Lectin-histochemistry (LHC) is mainly used to define the presence of glycoconjugate substances associated with different stages and/or secretion of the cells. Different studies have been performed for the placenta of other species of ruminants, such as bovines, pronghorn, giraffes,

and okapis (Jones et al., 2015; Jones et al., 2017). However, in the case of water buffaloes, these studies were partial, and only BNC were analyzed (Carvalho et al., 2006). Therefore, the aim of this study was to compare the glycosylation pattern of placenta and uterus of water buffaloes and bovine at the first trimester of gestation (98 days) by LHC.

Materials and Methods

Two adult Mediterranean female water buffaloes (*B. bubalis*) (Buf1) and two Angus cows (*B. taurus*) (Bov1) from healthy and reproductively normal herds aged between 5 and 7 years old were randomly selected from a group of animals inseminated on the same day.

All animals were confirmed pregnant 30 days after artificial insemination and examined weekly between the 30 to 98 days of gestation (dg) by serial ultrasound scans. At 98 dg, all the animals were sent to a commercial slaughterhouse where both the placenta and uterus were collected. Tissues were analyzed in the post-mortem room, and five samples from cotyledon, intercotyledonary area, and endometrium from every placenta and uterus respectively were taken and stored inside of standard histological cassettes and fixed in 10% formalin solution.

LHC was carried out as previously described (Diaz et al., 2017; Fernández et al., 2014). Briefly, genital tracts were collected, dissected, fixed in 10% buffered, dehydrated through graded alcohol and xylene, and embedded in paraffin wax. Sections (5 µm) were dewaxed and treated with 0.3% hydrogen peroxide in methanol for 30 min at room temperature (to inhibit the endogenous peroxidase) and rinsed four times in 0.01 M phosphate-buffered saline (PBS) (pH 7.2). The sections were then incubated for 1 h at room temperature (RT) with biotinylated lectins. A pattern of twelve lectins (Lectin Kit BK 1000; Vectorlabs, Burlingame, CA, USA) (Tab. 1) were assessed. Lectin concentration was 30 mg/mL in PBS for all lectins except

TABLE 1

Lectins used in this study and their major specificities

Lectin	Acronym	Binding Specificity
Concanavalin A	Con A	α -D-Man > α -D-Glc
<i>Dolichos biflorus</i> Agglutinin	DBA	α -D-GalNAc
<i>Lens culinaris</i> Agglutinin	LCA	α -Man
Peanut Agglutinin	PNA	Gal β 1,3GalNAc β 1-> Gal β 1,4GalNAc β 1
<i>Phaseolus vulgaris</i> Erythroagglutinin	PHA-e	Bisected complex N-Linked sequences
<i>Pisum sativum</i> Agglutinin	PSA	α -Man, α -Glc
<i>Ulex europaeus</i> I	UEA-I	α -L-Fuc
Wheat Germ Agglutinin	WGA	α -D-GlcNAc > Neu- Nac
Soy Bean Agglutinin	SBA	α -D-GalNAc and α / β -Gal
Succinyl-Wheat Germ Agglutinin	sWGA	β 1-4-D- GlcNAc
<i>Bandeirea simplifolia</i> Agglutinin I	BSA-I	α 1-D-Gal
<i>Ricinus Communis</i> I	RCA-I	α / β -D-Gal

Adapted from Jones et al. (1999) and Fernández et al. (2014).

PNA, for which the concentration was 10 mg/mL. The slides were incubated with an avidin-biotin-peroxidase complex (ABC, Vectorlabs, Burlingame, CA, USA) for 45 min at RT. The horseradish peroxidase was activated by incubation for 1–2 min with a diaminobenzidine commercial kit (Dako, Carpinteria, CA, USA). Specimens were rinsed in distilled water, dehydrated with graded ethanol solutions, cleared in xylene, and mounted in Permount (Fisher Scientific International, Hampton, NH, USA). Negative control samples were similarly processed but without lectin incubation. The intensity of lectin binding was semi-quantitatively scored according to the following scale: 0 (negative), 1 (lightly positive), 2 (moderately positive), and 3 (strongly positive) (Cobo *et al.*, 2004). In addition, a sample of every tissue was stained with hematoxylin-eosin (H&E) for histology assessment.

Results

In the chorionic epithelium, the intensity of the lectins' response showed differences between species. BNC presented differences by PSA, SWGA, PNA and BSA-1 (Fig. 1). The mononuclear cells showed also differences in the cytoplasm but with LCA, PSA, PHA-e, DBA, BSA-1, PNA lectins, and in the glycocalyx of these cells with SBA (Fig. 1).

In the endometrial glandular cells, differences in intensity were also presented in the apical cellular membrane and the glandular secretion by DBA and RCA-1 lectins and in the cellular cytoplasm of the glandular cells by PHA-e, BSA-1, WGA, and SBA lectins (Figs. 2 and 3). The lectin binding pattern for the twelve lectins in the placenta and endometrial glands of buffaloes and cattle are summarized in Tab. 2.

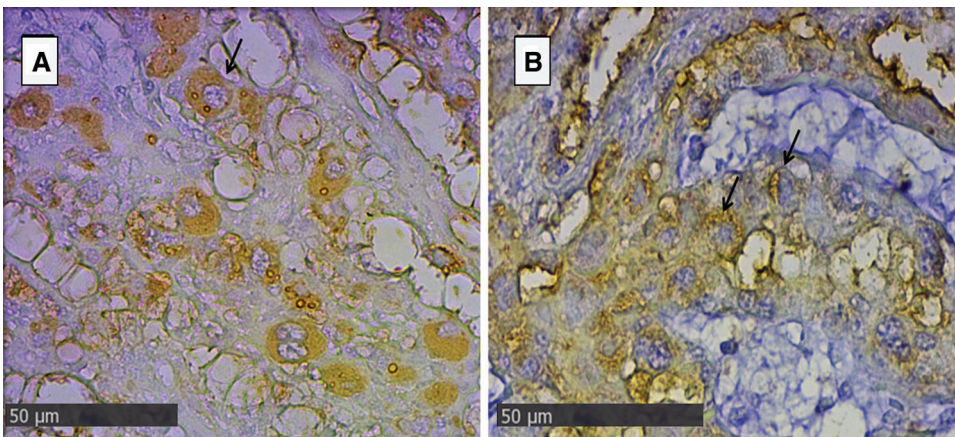

FIGURE 1. Trophoblast of placenta from groups Bov1 (A) and Bub1 (B). Both show strong positive binding of BNC (arrow), but in B, mononuclear cells were also moderately bound with SBA lectin (400×).

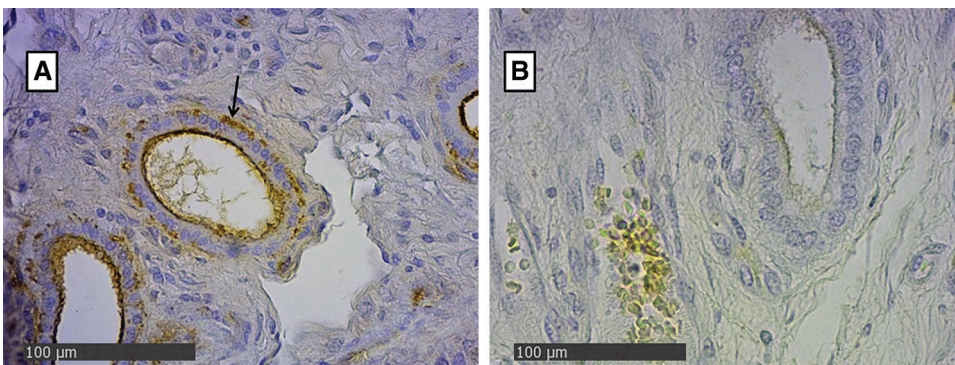

FIGURE 2. Endometrial glands of groups Bov1 (A) and Buf1 (B). (A) Strongly positive staining in both apical and basal (arrow) of endometrial cells, and in B, apical cytoplasm and glycocalyx cells present a light positive staining. DBA Lectin (400×).

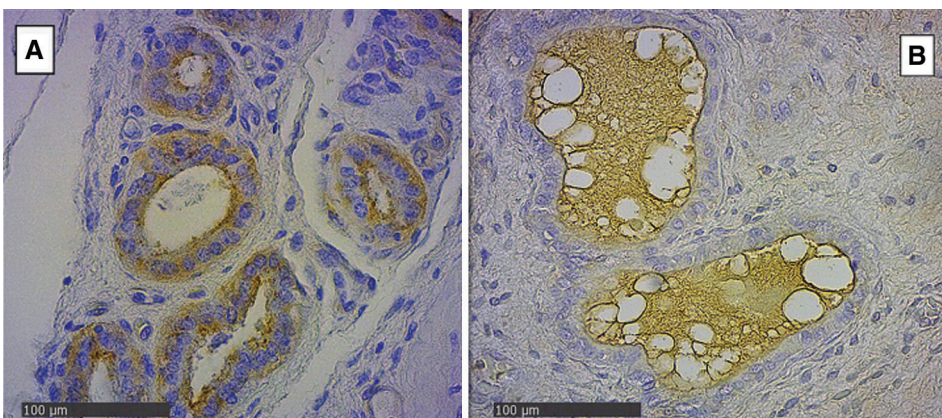

FIGURE 3. Endometrial glands of groups Bov1 (A) and Buf1 (B). Strongly positive staining in basal and apical cytoplasm of endometrial cells, and B, only secretion of glandular endometrial cells shows a light positive staining. SBA Lectin (400×).

TABLE 2

Lectin staining of trophoblast and endometrial glands in water buffaloes and cattle

Lectin	Group	Endometrial Glands					Conective tissue	Endothelium	Chorion			
		Apical Cytoplasm	Basal Cytoplasm	Secretion	Mesenchyme	Trophoblast						
						Binucleated Cells			Citoplasm	Glycocalix		
LCA	Buf1	1	1	3	1	3	3	2	1	1		
	Bov1	1	2	3	1	2	3	2	2	0		
PSA	Buf1	1	1	3	2	3	3	0-1	0-1	0		
	Bov1	1	1	3	3	2	2	1-3	2	0		
PHAE	Buf1	1	2	2-3	3	2	3	2	1-2	3		
	Bov1	0	0	3	3	3	3	2	1	3		
UEA-I	Buf1	0	0	1	1	0	0	0	0	0		
	Bov1	0	0	0	1	0	0	0	0	0		
DBA	Buf1	1	1	1	0	0	0-1	3	0	0		
	Bov1	0	2	3	0	0	0	3	0	0		
BSA-I	Buf1	1	1	3	3	3	2	3	1	3		
	Bov1	2	2-3	3	3	3	3	2	2	3		
SWGA	Buf1	1	1	3	0	3	3	1-3	0-2	3		
	Bov1	3	1	3	0	3	3	0	0	3		
WGA	Buf1	3	1	3	3	3	3	0-1	1-2	2-3		
	Bov1	1	2	3	3	2	3	0	2	3		
PNA	Buf1	2-3	1-2	3	0	0	3	2	1	3		
	Bov1	3	1	3	0	0	3	3	3	3		
CON-A	Buf1	1-2	2	3	3	0	3	2	2	3		
	Bov1	2	2	3	3	0	3	2	2	3		
RCA-I	Buf1	1	1	2	3	3	3	1	1	3		
	Bov1	1	1	3	2-3	3	3	1	1	3		
SBA	Buf1	1	1	3	0-1	3	0	3	0	0		
	Bov1	2	2	3	0	3	0	3	0	3		

0: Negative, 1: Lightly positive, 2: Moderately positive, and 3: Strongly positive.

No significant pathological lesions were observed, neither gross nor histologically (HE-staining).

Discussion

Water buffalo production has exponentially increased in the last decade. This increase has been based on their capacity to adapt to subtropical and tropical climates, where bovine production could be limited (Konrad *et al.*, 2012). Additionally, this species appears to be resistant to some diseases, showing, for example, a lower rate of abortion than bovines to Neosporosis despite being susceptible to the infection (Reichel *et al.*, 2015). However, the origin of this difference is not entirely understood. The differences between species found in the pattern of saccharides during gestation could be an explanation of this feature because of the relationship between microorganisms and receptors in the host cells in the initial infection and the

following pathogenesis associated with the infection (Cobo *et al.*, 2004).

The high reactivity of the placenta and endometrial tissues to lectin binding in different species denotes the active function of the glycosides as components for recognition during the union between cells, as in the process of placental remodeling that occurs in the gestation of many species (Fernández *et al.*, 2014; Munson *et al.*, 1989) as well as the cellular recognition by the pathogens and in gestational losses (Cobo *et al.*, 2004; Woudwyk *et al.*, 2015). The LHC technique is used to recognize the distribution and concentration of glycosides as an indirect method to evaluate pathological changes due to pathogen infections in the placenta that could affect the pregnancy (Calkavur *et al.*, 2015; Cobo *et al.*, 2004). Consequently, the definition of a normal pattern is essential to analyze the variations in glycosylation at the maternofetal interface caused by microorganisms, chemicals, or another pathological agent.

The LHC patterns have been analyzed in different species, including dogs (Fernández *et al.*, 2000), domestic cats (Fernández *et al.*, 2014), cattle (Munson *et al.*, 1989), elephants (Jones *et al.*, 2004b), hyenas (Enders *et al.*, 2006), horses (Jones *et al.*, 1999), camelids (Jones *et al.*, 2002), and peccary (Jones *et al.*, 2004a), among others. Although cattle and water buffaloes are close phylogenetically, being both in the Family Bovidae, they have some differences such as in karyotype or the length of gestation (Carvalho *et al.*, 2006). Consequently, the glycosylation patterns in parts of the genital tract or the placenta could not be directly extrapolated from one species to the other as demonstrated in the case of giraffe and okapis, which show several differences suggesting that embryo transfer would not be successful between them (Jones *et al.*, 2015). Previously, in water buffaloes, the pattern of glycosylation had been determined only in BNC (Carvalho *et al.*, 2006). In this study, the presence of glycosides in other parts of the placentome was evaluated and compared with those of cattle, a species which has been well documented following the example of a previous study where patterns of glycosylation in related species were compared (Jones *et al.*, 2015).

In bovines, the glycosylation patterns in the placenta found in this study are similar to those reported by different authors (Jones *et al.*, 2015; Munson *et al.*, 1989), adding confidence to the results. In water buffaloes, like in other species of ruminants such as giraffe, okapi, African buffalo, greater Malayan chevrotain, deer, domestic goat, pronghorn, springbok, and impala, the BNC presented a high concentration of GalNAc residues demonstrated as a strong positive reaction with DBA and SBA lectin (Jones *et al.*, 2015; Jones *et al.*, 2017; Klisch *et al.*, 2010; Schmidt *et al.*, 2006). These results were also consistent with those reported previously in water buffaloes (Carvalho *et al.*, 2006). When comparing the positivity with other lectins, BNC in cattle and buffaloes expressed an abundant concentration of D-Man and/or D-Gluc (recognized by LCA), bisected bi-/tri- antennary, complex N-linked sequences (recognized by PHA-e), Gal α , 3Gal- and /or Gal α 1, 4Gal (recognized by BSA-1), Gal β 1,3GalNAc β 1 (recognized by PNA), and α -Mannose in non-bisected bi-/tri- antennary, complex N-linked sequences (recognized by PSA), H type 2 antigen [L-Fuc(1,2)Gal1,4GlcNAc1-] (recognized by UEA-1), β 1-4-D- GlcNAc (recognized by SWGA), Di-N-acetyl chitobiose, N-acetyl lactosamine and/or some sialyl residues NAc (recognized by WGA), α -D-glucosyl and α -D-mannosyl residues in high mannose, intermediate and small complex N-linked sequences (recognized by Con-A), and β -D-Gal and/or α -D-Gal (recognized by RCA-1).

Although both species present similarities in the patterns of glycosylation, as were observed in other related species of ruminants, some differences were also found. Mononuclear cells expressed different concentrations of α -Man residues (recognized by LCA), non-bisected form of complex N-glycan D-GlcNAc (recognized by PSA), α -D-GalNAc (recognized by BSA-1), β 1-4-D- GlcNAc (recognized by SWGA), Gal β 1,3GalNAc β 1 (recognized by PNA) in their cytoplasm, as well as for α -Man residues (recognized by LCA) and α -D-GalNAc and α -or β -Gal (recognized by SBA) in their glycocalyx. Furthermore, endometrial glands also presented differences between species. Luminal content of these glands expressed a higher concentration of β -D-Gal; α -

D-Gal (recognized by RCA-1) in bovines than in water buffaloes. In glandular cells, the concentration of bisected complex N- Linked sequences (recognized by PHA-e), α 1-D Gal (recognized by BSA-1), β 1-4-D- GlcNAc (recognized by SWGA), α -D-GlcNAc (recognized by WGA), and α -or β -Gal (recognized by SBA) presented differences between the species with the staining being more intense in the buffaloes for PHA-e, and in the apical cytoplasm for WGA and less intense for BSA-1, and SBA, and in the apical cytoplasm for WGA.

The glycosylation patterns of water buffalo and bovines present some similarities which could be associated with their close phylogenetic relationship. However, the differences found in this study suggests that both species diverged from each other and provides an explanation for the failure of the chimera between these two species.

The successful production of interspecies chimeras seems to be related to a complementary glycoside pattern that regulates the recognition between the trophectoderm of the blastocyst and the endometrium of the maternal uterus, making the implantation of the embryo viable (Jones and Aplin, 2009; Wu *et al.*, 2016). In fact, the chances of successful embryonic implantation are greatly increased whether the implanting embryo has outer trophectoderm cells from the recipient species (Rossant *et al.*, 1982; Rossant *et al.*, 1983). Therefore, the unsuccessful hybrid or embryo transfers between these species (Drost *et al.*, 1986; Patil and Totey, 2003) could be explained by the differences found in this study, in coincidence with those differences found in other species previously reported (Jones and Aplin, 2009).

Although the number of animals used for this study was evaluated to be the minimal necessary respecting the ethical issues and the economic limitations implied on the sacrifice of large animals, the sample size was sufficient to allow conclusions to be drawn from the experiment.

Conclusion

The findings of this study support the hypothesis, which claims that the failure in the embryo implantation between *B. bubalis* and *B. taurus*, as well as in other closely related and/or interbreeding species, is related to the difference in the glycosylation pattern in the maternal-fetal interface between these species. Additionally, this is the first study to provide a typical lectin pattern for uterus and placenta of water buffaloes, which can be used in future related studies.

Acknowledgement: The authors thank Dr. Karen Stevenson and Morag Livingstone from Moredun Research Institute, UK, for the English language suggestions.

Availability of Data and Materials: Data supporting in this article is detailed in this manuscript.

Copyright of Figures: All the figures and tables are original, and they have not presented in any place previously.

Ethics Approval: This study was carried out in strict accordance with the Animals (Scientific Procedures) Res N° 16/07 Disp. 174/09 of CICUAE-INTA. The experimental protocol was approved by the Animal Ethics Committee at the National Institute of Agricultural Technology (CICUAE-

INTA Mercedes) (Permit No. E01/12). The number of animals was determined according to the 3Rs principles of animal research (Replacement, Reduction, and Refinement). All animals used in this study were handled in strict accordance with good animal practices and the conditions, were fed on natural pasture grass in one paddock, and maintained using standard animal husbandry procedures. Clean water was available *ad libitum*. Veterinary monitoring was performed daily for any clinical signs, receiving treatment for any secondary disease following standard veterinary practices.

Funding Statement: This study was funded by the UNLP V-273.

Conflicts of Interest: The authors declare that they have no conflicts of interest to report regarding the present study.

References

- Calkavur S, Erdemir G, Onay H, Altun Koroglu O, Yalaz M, Zekioglu O, Aksu G, Ozkinay F, Akercan F, Kultursay N (2015). Mannose-binding lectin may affect pregnancy outcome. *Turkish Journal of Pediatrics* **57**: 26–33.
- Carvalho AF, Klisch K, Miglino MA, Pereira FT, Bevilacqua E (2006). Binucleate trophoblast giant cells in the water buffalo (*Bubalus bubalis*) placenta. *Journal of Morphology* **267**: 50–56. DOI 10.1002/jmor.10387.
- Cobo ER, Campero CM, Gimeno EJ, Barbeito CG (2004). Lectin binding patterns and immunohistochemical antigen detection in the genitalia of *Tritrichomonas foetus*-infected heifers. *Journal of Comparative Pathology* **131**: 127–134. DOI 10.1016/j.jcpa.2004.02.003.
- Diaz MC, Gonzalez NV, Zanuzzi CN, Najle R, Barbeito CG (2017). Lectin histochemistry for detecting cadmium-induced changes in the glycosylation pattern of rat placenta. *Biotechnic and Histochemistry* **92**: 36–45. DOI 10.1080/10520295.2016.1185668.
- Drost M, Wright JM, Elsdon RP (1986). Intergeneric embryo transfer between water-buffalo and domestic cattle. *Theriogenology* **25**: 13–23. DOI 10.1016/0093-691X(86)90180-9.
- Enders AC, Blankenship TN, Conley AJ, Jones CJ (2006). Structure of the midterm placenta of the spotted hyena, *Crocuta crocuta*, with emphasis on the diverse hemophagous regions. *Cells Tissues Organs* **183**: 141–155. DOI 10.1159/000095988.
- Fehilly CB, Willadsen SM, Tucker EM (1984). Interspecific chimaerism between sheep and goat. *Nature* **307**: 634–636. DOI 10.1038/307634a0.
- Fernández PE, Barbeito CG, Portiansky EL, Gimeno EJ (2000). Intermediate filament protein expression and sugar moieties in normal canine placenta. *Histology and Histopathology* **15**: 1–6.
- Fernández PE, Diessler ME, Pachame A, Ortega HH, Gimeno EJ, Portiansky EL, Barbeito CG (2014). Intermediate filament proteins expression and carbohydrate moieties in trophoblast and decidual cells of mature cat placenta. *Reproduction in Domestic Animals* **49**: 263–269. DOI 10.1111/rda.12265.
- Jainudeen MR, Hafez ESE (2000). Cattle and buffalo. In: Hafez B, Hafez ESE, eds. *Reproduction in farm animals. 7th edition, Maryland, USA: Lippincott Williams and Wilkins*.
- Jones CJ, Abd-Elnaeim M, Bevilacqua E, Oliveira LV, Leiser R (2002). Comparison of uteroplacental glycosylation in the camel (*Camelus dromedarius*) and alpaca (*Lama pacos*). *Reproduction* **123**: 115–126. DOI 10.1530/rep.0.1230115.
- Jones CJ, Aplin JD (2009). Glycosylation at the fetomaternal interface: Does the glycode play a critical role in implantation? *Glycoconjugate Journal* **26**: 359–366. DOI 10.1007/s10719-008-9152-6.
- Jones CJ, Santos TC, Abd-Elnaeim M, Dantzer V, Miglino MA (2004a). Placental glycosylation in peccary species and its relation to that of swine and dromedary. *Placenta* **25**: 649–657. DOI 10.1016/j.placenta.2003.12.007.
- Jones CJ, Wilsher SA, Wooding FB, Benirschke K, Allen WR (2015). The binucleate cell of okapi and giraffe placenta shows distinctive glycosylation compared with other ruminants: A lectin histochemical study. *Molecular Phylogenetics and Evolution* **83**: 184–190. DOI 10.1016/j.ympev.2014.12.004.
- Jones CJ, Wooding FB, Dantzer V, Leiser R, Stoddart RW (1999). A lectin binding analysis of glycosylation patterns during development of the equine placenta. *Placenta* **20**: 45–57. DOI 10.1053/plac.1998.0354.
- Jones CJ, Wooding FB, Mathias SS, Allen WR (2004b). Fetomaternal glycosylation of early placentation events in the African elephant *Loxodonta africana*. *Placenta* **25**: 308–320. DOI 10.1016/j.placenta.2003.10.005.
- Jones CJP, Silvia WJ, Hamilton CH, Geary TW, Zezeski AL, Wooding FBP (2017). Glycosylation and immunocytochemistry of binucleate cells in pronghorn (*Antilocapra americana*, Antilocapridae) show features of both Giraffidae and Bovidae. *Placenta* **57**: 216–222. DOI 10.1016/j.placenta.2017.07.011.
- Klisch K, Wooding FB, Jones CJ (2010). The glycosylation pattern of secretory granules in binucleate trophoblast cells is highly conserved in ruminants. *Placenta* **31**: 11–17. DOI 10.1016/j.placenta.2009.11.001.
- Konrad JL, Moore DP, Crudeli G, Caspe SG, Cano DB, Leunda MR, Lischinsky L, Regidor-Cerrillo J, Odeon AC, Ortega-Mora LM, Echaide I, Campero CM (2012). Experimental inoculation of *Neospora caninum* in pregnant water buffalo. *Veterinary Parasitology* **187**: 72–78. DOI 10.1016/j.vetpar.2011.12.030.
- Kochhar HP, Rao KA, Luciano A, Totey S, Gandolfi F, Basur P, King W (2002). *In vitro* production of cattle-water buffalo (*Bos taurus*—*Bubalus bubalis*) hybrid embryos. *Zygote* **102**: 155–162. DOI 10.1017/S0967199402002216.
- Munson L, Kao JJ, Schlafer DH (1989). Characterization of glycoconjugates in the bovine endometrium and chorion by lectin histochemistry. *Journals of Reproduction and Fertility* **87**: 509–517. DOI 10.1530/jrf.0.0870509.
- Patil S, Totey S (2003). Developmental failure of hybrid embryos generated by *in vitro* fertilization of water buffalo (*Bubalus bubalis*) oocyte with bovine spermatozoa. *Molecular Reproduction and Development* **64**: 360–368. DOI 10.1002/mrd.10269.
- Reichel MP, Mcallister MM, Nasir A, Moore DP (2015). A review of *Neospora caninum* in water buffalo (*Bubalus bubalis*). *Veterinary Parasitology* **212**: 75–79. DOI 10.1016/j.vetpar.2015.08.008.
- Rossant J, Mauro VM, Croy BA (1982). Importance of trophoblast genotype for survival of interspecific murine chimaeras. *Development* **69**: 141–149.
- Rossant J, Vijn M, Siracusa LD, Chapman VM (1983). Identification of embryonic cell lineages in histological sections of *M. musculus* in-equilibrium *M. caroli* chimaeras. *Development* **73**: 179–191.
- Schmidt S, Gerber D, Soley JT, Aire TA, Boos A (2006). Histomorphology of the uterus and early placenta of the African buffalo (*Syncerus caffer*) and comparative placentome morphology of the African buffalo and cattle (*Bos taurus*). *Placenta* **27**: 899–911. DOI 10.1016/j.placenta.2005.09.008.
- Williams TJ, Munro RK, Shelton JN (1990). Production of interspecies chimeric calves by aggregation of *Bos indicus*

- and *Bos taurus* demi-embryos. *Reproduction, Fertility and Development* **2**: 385–394. DOI 10.1071/RD9900385.
- Wooding FBP (1992). The synepitheliochorial placenta of ruminants: Binucleate cell fusions and hormone production. *Placenta* **13**: 101–113. DOI 10.1016/0143-4004(92)90025-O.
- Wooding FBP, Burton GJ (2008). *Comparative placentation: Structures, functions and evolution*. Berlin: Springer Science and Business Media.
- Woudwyk MA, Zanuzzi CN, Nishida F, Gimeno EJ, Soto P, Monteavaro CE, Barbeito CG (2015). Apoptosis and cell proliferation in the mouse model of embryonic death induced by *Trichomonas foetus* infection. *Experimental Parasitology* **156**: 32–36. DOI 10.1016/j.exppara.2015.05.013.
- Wu J, Greely HT, Jaenisch R, Nakauchi H, Rossant J, Belmonte JC (2016). Stem cells and interspecies chimaeras. *Nature* **540**: 51–59. DOI 10.1038/nature20573.