### **ORIGINAL ARTICLE**



# Prenatal detection of critical cardiac outflow tract anomalies remains suboptimal despite revised obstetrical imaging guidelines

Heather Y. Sun MD<sup>1</sup> James A. Proudfoot MSc<sup>2</sup> Rachel T. McCandless MD<sup>1</sup>

<sup>1</sup>Division of Pediatric Cardiology, Department of Pediatrics, Rady Children's Hospital, University of California, San Diego, California

<sup>2</sup>Altman Clinical and Translational Research Institute, University of California, San Diego, California

#### Correspondence

Heather Y. Sun, Division of Pediatric Cardiology, Department of Pediatrics, Rady Children's Hospital, University of California, 3020 Children's Way, MC 5004, San Diego, CA 92123.

Email: hsun@rchsd.org

#### **Funding information**

This study was partially funded by the National Institutes of Health, Grant/Award Number: Grant UL1TR001442 of CTSA.

#### **Abstract**

Background: Fetal echocardiography can accurately diagnose critical congenital heart disease prenatally, but relies on referrals from abnormalities identified on routine obstetrical ultrasounds. Critical congenital heart disease that is frequently missed due to inadequate outflow tract imaging includes anomalies such as truncus arteriosus, double outlet right ventricle. transposition of the great arteries, tetralogy of Fallot, pulmonary stenosis, and aortic stenosis. Objective: This study evaluated the prenatal detection rate of critical outflow tract anomalies in a single urban pediatric hospital before and after "AIUM Practice Guideline for the Performance of Obstetric Ultrasound Examinations," which incorporated outflow tract imaging.

Design: Infants with outflow tract anomalies who required cardiac catheterization and/or surgical procedure(s) in the first 3 months of life were retrospectively identified. This study evaluated two time periods; pre-guidelines from June 2010 to May 2013 and post-guidelines from January 2015 to June 2016. June 2013-December 2014 was excluded as a theoretical period necessary for obstetrical practices to implement the revised guidelines.

Results: Overall, prenatal diagnosis occurred in 55% of infants with critical outflow tract anomalies; of the three most common defects, prenatal diagnosis occurred in 53% of D-transposition of the great arteries, 63% of tetralogy of Fallot, and 80% of double outlet right ventricle patients. Pre-guidelines, prenatal diagnosis occurred in 52% (52 of 102) infants with critical outflow tract anomalies requiring early cardiac intervention. Post-guidelines, prenatal diagnosis occurred in 61% (33 of 54) infants, not significantly different than the prenatal detection rate pre-guidelines (P = .31).

Conclusions: Despite revised obstetrical guidelines highlighting the importance of outflow tract imaging, referrals and prenatal diagnosis of these types of critical congenital heart disease remain low. Education of obstetrical sonographers and practitioners who perform fetal anatomic screening is vital to increase referrals and prenatal detection of critical outflow tract anomalies.

#### KEYWORDS

fetal cardiology, fetal echocardiography, prenatal diagnosis

#### 1 | INTRODUCTION

Congenital heart disease (CHD) is the most common congenital anomaly, accounting for approximately 1% of live births. About one in four infants with CHD have critical CHD requiring timely intervention after birth to prevent significant morbidity or mortality. Prenatal diagnosis of critical CHD by fetal echocardiogram (ECHO) leads to appropriate fetal cardiac care, delivery, and postnatal management in a pediatric cardiac center. Most referrals for fetal ECHO and subsequent accurate prenatal diagnosis of CHD rely primarily on abnormality detection on screening obstetrical anatomic ultrasound, as many cases of CHD occur in otherwise low-risk pregnancies. A.5

Until recently, obstetric anatomic ultrasound guidelines for cardiac evaluation mandated only a four-chamber view, with "views of the outflow tracts attempted as part of the cardiac screening."6 Critical CHD that can be missed by imaging only the four-chamber view (Figure 1A) include outflow tract anomalies such as D-transposition of the great arteries (TGA) (Figure 1B and C), congenitally corrected-TGA (cc-TGA), tetralogy of Fallot (TOF), double outlet right ventricle (DORV), pulmonary atresia with intact ventricular septum (PA/IVS), truncus arteriosus, pulmonary stenosis, and aortic stenosis. Many of these defects require surgical or cardiac catheterization intervention within the first few months of life and usually prior to discharge after delivery. In this study, we defined critical CHD as a cardiac defect requiring cardiac catheterization and/or surgical procedure(s) in the first 3 months of life, with a focus on outflow tract anomalies. Studies have demonstrated the ability of fetal ECHO to predict the need for urgent postnatal intervention, 7-9 as well as improved neonatal outcomes with prenatal diagnosis. 10-12 With evidence supporting the value of ventricular outflow tract imaging, <sup>13</sup> in June 2013, the American Institute of Ultrasound in Medicine (in conjunction with the American College of Radiology, American College of Obstetricians

and Gynecologists, and the Society of Radiologists in Ultrasound) updated its obstetrical ultrasound guidelines to include evaluation of the ventricular outflow tracts.<sup>14</sup>

#### 2 | OBJECTIVE

As the San Diego region's only pediatric cardiac and cardiovascular surgery center, all neonates with critical CHD potentially requiring interventional management are cared for at Rady Children's Hospital. The primary objective of this retrospective study was to evaluate the prenatal detection rate of critical outflow tract anomalies in neonates at Rady Children's Hospital with critical outflow tract CHD before and after theoretical implementation of the 2013 updated obstetrical imaging guidelines. Ideally, the majority of neonates with critical outflow tract CHD should have been detected by prenatal ventricular outflow tract imaging on obstetrical ultrasound.

#### 3 | METHODS

### 3.1 | Study design

Infants with critical CHD requiring cardiac catheterization and/ or surgical procedure(s) in the first 3 months of life were retrospectively identified through Rady Children's Hospital cardiac and electronic medical record databases. Infants were subdivided into two time frames; the pre-guideline time frame consisted of infants requiring procedures between June 2010 and May 2013, while the post-guideline time frame consisted of infants requiring procedures between January 2015 and June 2016. The timeframe between June 2013 and December 2014 was specifically excluded to allow for theoretical time necessary for obstetrical providers to

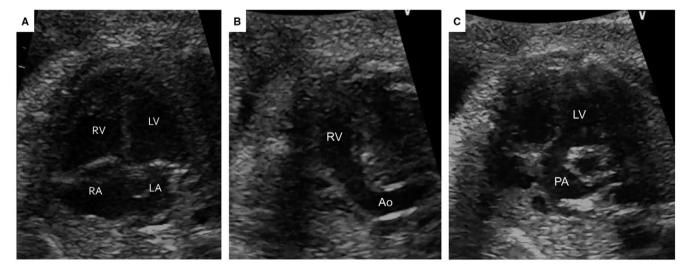

**FIGURE 1** (A) Normal appearing cardiac four-chamber view with abnormal parallel, (B) right ventricular, and (C) left ventricular outflow tracts in a fetus with D-transposition of the great arteries. Abbreviations: RV, right ventricle; LV, left ventricle; RA, right atrium; LA, left atrium; Ao, aorta; PA, pulmonary artery

implement the recommended guidelines into daily practice. Actual implementation of outflow tract imaging per the new guidelines was at the discretion of individual obstetrical practices; there is currently no universal training of all obstetrical sonographers given the large number of practices in San Diego county.

Infants with the following cardiac outflow tract anomalies identifiable by outflow tract imaging were included: D-TGA, cc-TGA. TOF. DORV. PA/IVS. truncus arteriosus, pulmonary stenosis. and aortic stenosis. Although cc-TGA should also be detectable by the four-chamber view, cc-TGA was included in this study, as it may be unrealistic to expect the general obstetrical screening sonographer the nuance of differentiating the morphologic right versus left ventricle. Those with other forms of CHD potentially diagnosable by the four-chamber view were excluded (ie atrioventricular canal defects or single ventricle lesions such as hypoplastic right or left heart syndrome). Isolated aortic coarctation without aortic valve stenosis was also excluded as it is not reliably expected to be diagnosed prenatally. Rady Children's Hospital also serves as the primary referral center for infants with CHD from Hawaii and the Pacific Islands; out-of-state patients were excluded. The study was approved by the Institutional Review Boards of Rady Children's Hospital and University of California, San Diego.

### 3.2 | Statistical analysis

Interval variables were expressed as mean standard deviation or median (range). Categorical variables were counted and expressed as frequencies or percentages. Due to the non-normality of most of our continuous study outcomes, the Mann-Whitney U test was used as a robust rank-based statistic to determine if there was a significant difference between pre-guidelines and post-guidelines or prenatal and postnatal diagnosis groups. Due to some small expected cell counts, Fisher's exact test was used to compare categorical variables across groups. A *p* value less than .05 was considered statistically significant. All analyses were performed using the latest version of R software (version 3.3.2).

**TABLE 1** Maternal demographics, by timing of diagnosis

#### Prenatal diagnosis Postnatal diagnosis n = 86 (%) n = 70 (%) p value Maternal race .99 White 34 (40%) 28 (40%) Hispanic 32 (37%) 26 (37%) Asian 10 (12%) 7 (10%) African American 3 (3%) 3 (4%) American Indian 0 1 (1%) Hawaiian 1 (1%) 0 Unknown/not reported 6 (7%) 5 (7%) Maternal insurance type .41 Private 53 (62%) 38 (54%) **Public** 33 (38%) 32 (46%)

### 4 | RESULTS

All but one of the mothers in each time frame had reportedly received standard prenatal care. There was no association between maternal race or type of health insurance and prenatal versus postnatal diagnosis (P = .99 and .41, respectively) (Table 1).

Overall, prenatal diagnosis occurred in 55% of infants with critical outflow tract anomalies. Prenatal diagnosis occurred at a mean age of  $26.7\pm4.8$  weeks gestational age. Postnatal diagnosis of a critical outflow tract anomaly was mostly made on day of life 1 or 2 (range 1–71 d) (Table 2). The most common clinical findings leading to postnatal diagnosis of CHD were hypoxemia, murmur, or failed pulse oximetry screening. Seven percent of patients (11 of 153 newborns) were discharged prior to diagnosis; none of these patients had ductal dependent lesions. Of the three most common defects, prenatal diagnosis occurred in 54% of D-TGA, 63% of TOF, and 80% of DORV patients (Figure 2).

Fifty percent of the infants required transfer from the delivery hospital to our institution; the other infants were born at our adjoining women's hospital. Sixty-three percent had ductal dependent lesions for systemic or pulmonary blood flow. Most infants (86%) required intervention prior to hospital discharge. Three infants died without procedural intervention due to withdrawal of care. The first cardiac intervention occurred at a median age of 6 days (range 0–88 d), with 51 infants undergoing only cardiac catheterization, 69 infants undergoing only surgical palliation/repair, and 33 infants undergoing both catheterization followed by surgical palliation/repair within the first 3 months.

### 4.1 | Prenatal versus postnatal diagnosis

Prenatally diagnosed infants had a statistically significant slightly earlier gestational age at birth (37.7  $\pm$  2.4 wk vs. 37.9  $\pm$  3.4 wk in postnatally diagnosed infants, P = .03). Prenatally diagnosed infants had statistically lower birth weights (2.97  $\pm$  0.69 kg vs. 3.18  $\pm$  0.64 kg, P = .02) and 5-minute Apgar scores (7.9  $\pm$  1.6 vs. 8.4  $\pm$  0.9, P = .01). There was a higher frequency of ductal dependent lesions in those

**TABLE 2** Patient characteristics, by timing of diagnosis

	Prenatal diagnosis n = 84	Postnatal diagnosis n = 65	p value
Timing of diagnosis	Gestational age 26.7 ± 4.8 wk	Day of life 1 (1-71)	n/a
Gestational age at birth (weeks)	37.7 ± 2.4	37.9 ± 3.4	.03
Birth weight (kg)	2.97 ± 0.69	3.18 ± 0.64	.02
Apgar score			
1 min of life	6.9 ± 2.1	7.2 ± 1.9	.47
5 min of life	7.9 ± 1.6	$8.4 \pm 0.9$	.01
Genetic syndrome and/or extracardiac anomaly	28 (33%)	14 (20%)	.10
Ductal dependent	63 (73%)	35 (50%)	.004
Highest pre-intervention lactate	3.07 ± 2.05	4.30 ± 4.48	.08
Pre-intervention inotropic support	21 (26%)	17 (26%)	.99
Timing of first Intervention (day of life)	6 (0-88)	5 (0-84)	.19

Continuous data are reported as mean  $\pm$  SD or median (range), as appropriate, and categorical data are reported as count (percentage).

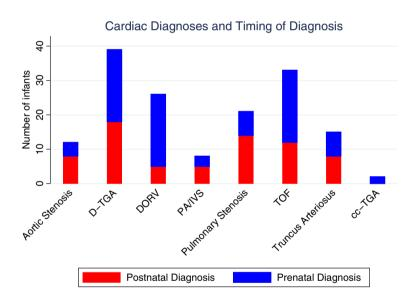

**FIGURE 2** Overall cardiac diagnoses and timing of diagnosis [Colour figure can be viewed at wileyonlinelibrary.com]

prenatally diagnosed (73% vs. 50% postnatally diagnosed, P = .004). There was no significant difference in degree of pre-intervention lactic acidosis, need for pre-intervention inotropic support, or number of days to first intervention (Table 2).

### 4.2 | Pre-guidelines vs. post-guidelines

Pre-guideline revision, between June 2010 and May 2013, 102 of 424 infants with critical CHD had outflow tract anomalies potentially identifiable by outflow tract imaging which required cardiac catheterization or surgery within the first 3 months of life. Prenatal diagnosis occurred in 52% of the pre-guidelines group. Post-guidelines, between January 2015 and June 2016, 54 of 176 infants with critical CHD had outflow tract anomalies which required cardiac catheterization or surgery within the first 3 months of life. Prenatal

diagnosis occurred in 61% of the post-guidelines group, not significantly different than the prenatal detection rate pre-guidelines (P = .31) (Table 3 and Figure 3). The types of cardiac outflow tract anomalies pre-guidelines versus post-guidelines were similar (Table 3 and Figure 4). The timing of diagnosis was also not significantly different based on type of cardiac defect pre-guidelines vs. post-guidelines (Table 4 and Figure 5).

### 5 | DISCUSSION

Screening for congenital anomalies should occur during routine anatomic obstetrical ultrasound examination at approximately 18-20 weeks gestational age in all pregnancies.<sup>14</sup> The most common congenital anomaly is CHD, affecting approximately 1% of live

**TABLE 3** Patient characteristics, by time frame

	Pre-guidelines n = 102 (%)	Post-guidelines n = 54 (%)	p value
Timing of diagnosis			.31
Prenatal diagnosis	53 (52%)	33 (61%)	
Postnatal diagnosis	49 (48%)	21 (39%)	
Type of cardiac defect			.97
D-TGA	26 (26%)	13 (24%)	
TOF	19 (18%)	14 (26%)	
DORV	17 (16%)	9 (17%)	
Pulmonary stenosis	15 (15%)	6 (11%)	
Truncus arteriosus	10 (10%)	5 (9%)	
Aortic stenosis	8 (8%)	4 (7%)	
PA/IVS	6 (6%)	2 (4%)	
CC-TGA	1 (1%)	1 (2%)	
Prenatal care (if postnatal diagnosis)			.52
Yes	48 (98%)	20 (95%)	
No	1 (2%)	1 (5%)	
Gestational age (weeks)	38 ± 2.3	37.4 ± 3.8	.31
Birth weight (kg)	$3.1 \pm 0.7$	3 ± 0.7	.33

infants. $^1$  Of these, approximately 25% have critical CHD requiring timely intervention to prevent significant infant morbidity or mortality. $^2$ 

Although a multitude of maternal and/or fetal factors can prompt referrals for fetal ECHO to evaluate for the presence (or absence) of prenatal CHD,4 most CHD occurs in pregnancies without maternal or fetal risk factors.<sup>5</sup> Referrals for fetal ECHO in these particular cases rely solely on the identification of cardiac abnormalities on screening obstetrical ultrasound. Studies have shown that less experienced obstetric sonographers have lower detection rates of cardiac abnormalities on screening ultrasound. 15 In the mid-1990s, a single major referral center in New South Wales showed that obstetrics screening detected only 6.7% of ventricular outflow tract anomalies prenatally. 16 In 1992, a study at a single obstetrics center in the US also demonstrated significant limitations to the four-chamber view, with only 63% of all CHD detected, while the detection rate increased to 83% when ventricular outflow tract imaging was included.<sup>13</sup> Outflow tract imaging is practically feasible when incorporated into a standard screening protocol. 17

Despite increased awareness and education, prenatal detection of various forms of CHD remains low,<sup>18,19</sup> with outflow tract anomalies historically lower than for other types of critical CHD (such as single ventricle lesions).<sup>20</sup> Contemporary studies have shown a wide range of prenatal diagnosis rates for conotruncal anomalies (Table 5).<sup>21-28</sup> Many outflow tract anomalies can appear normal when visualizing only the four-chamber view (Figure 1A). The ability of obstetric anatomic ultrasound to identify outflow tract anomalies increases substantially when ventricular outflow tract imaging supplements the more traditional four-chamber view.<sup>18,19,29</sup> In June 2013, the American Institute of Ultrasound in Medicine

officially recognized the importance of imaging ventricular outflow tracts by updating its guidelines on obstetric anatomic ultrasound to include this critical outflow tract view into its basic cardiac examination. These guidelines (developed in conjunction with the American College of Radiology, American College of Obstetricians and Gynecologists, and the Society of Radiologists in Ultrasound) are the standard of care reference for obstetric practices in the United States. The International Society of Ultrasound in Obstetrics

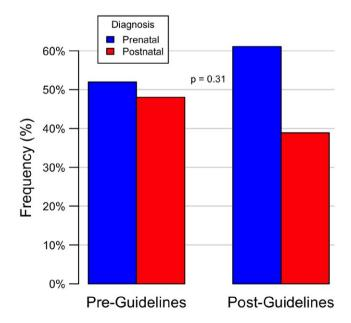

**FIGURE 3** Timing of diagnosis: pre-guidelines versus post-guidelines [Colour figure can be viewed at wileyonlinelibrary.com]

## Cardiac Diagnoses: Pre and Post Guidelines

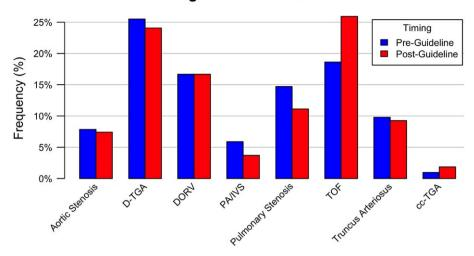

FIGURE 4 Cardiac diagnoses: pre-guidelines and post-guidelines [Colour figure can be viewed at wileyonlinelibrary.com]

	Pre-guideline % (# prenatal diagnosis/total)	Post-guideline % (# prenatal diagnosis/total)	p value
D-TGA	50% (13/26)	61% (8/13)	.73
TOF	58% (11/19)	71% (10/14)	.48
DORV	76% (13/17)	88% (8/9)	.62
Pulmonary stenosis	27% (4/15)	50% (3/6)	.35
Truncus arteriosus	50% (5/10)	40% (2/5)	.99
Aortic stenosis	50% (4/8)	0% (0/4)	.21
PA/IVS	33% (2/6)	50% (1/2)	.99

**TABLE 4** Prenatal detection rate of cardiac diagnoses, by time frame

and Gynecology also published similar guidelines to include outflow tract views.  $^{30}$ 

Fetal ECHO performed by fetal/pediatric cardiac sonographers with interpretation by fetal/pediatric cardiologists provide a more accurate prenatal cardiac diagnosis 31,32 as compared to obstetrical ultrasound. Fetal ECHO accurately detects simple and complex CHD, 3 such as outflow tract anomalies, 33-35 and allows for directed prenatal parental counseling as well as delivery management in an appropriate setting. The most common outflow tract anomalies, such as TOF, d-TGA, DORV with pulmonary stenosis, or DORV with malposed great arteries, can cause significant cyanosis and hypoxia after birth leading to poor neonatal outcomes if not appropriately treated in a timely manner; the long-term survival rates are high if appropriately treated. Prenatal detection with timely post-delivery access to cardiac medical and surgical management improves mortality rates and outcomes. 12,35,37,38

The overall prenatal detection rate of 55% in this study remains low in the modern era of specialty medicine capable of prenatally diagnosing and managing critical cardiac outflow tract anomalies. Despite the official revised obstetrical ultrasound guidelines, this study shows no significant difference in the prenatal diagnosis rate of these critical outflow tract anomalies following guideline revision.

The limitation stems primarily from lack of obstetrical identification of abnormalities—presumably from inadequate imaging of the ventricular outflow tracts on routine anatomic screening ultrasounds. This study supports the need for more resources dedicated to educating obstetrical sonographers and practitioners in optimizing imaging of ventricular outflow tracts and/or encouraging referrals for fetal echocardiograms if unable to confidently confirm normal outflow tracts.

In this study, prenatally diagnosed infants had a statistically significant earlier gestational age at birth, although the majority were still born at or near term. We speculate that prenatally detected CHD placed these pregnancies into a higher risk category and may have prompted increased pregnancy and fetal monitoring and a lower threshold for induction or delivery. Prenatally diagnosed infants also had slightly lower birth weights and 5-minute Apgar scores, which may have been related to their earlier gestational age at birth. The majority of infants had ductal dependent lesions and/or required intervention prior to hospital discharge, indicating high risk for hemodynamic compromise if not diagnosed and treated in an expeditious manner.

No differences were seen in pre-operative lactic acidosis, need for inotropic support, or number of days to first procedure between the prenatal and postnatal diagnosis groups. The

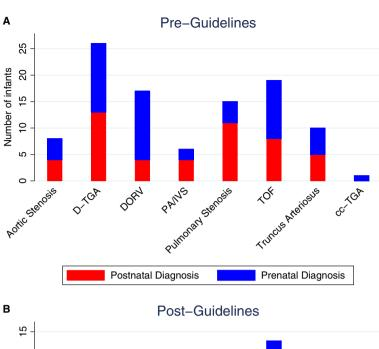

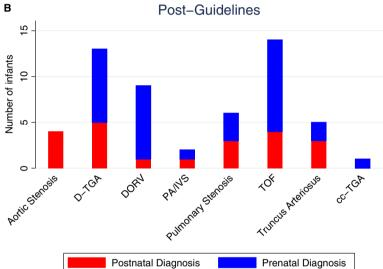

**FIGURE 5** Timing of diagnosis by cardiac diagnoses: (A) Pre-Guidelines and (B) Post-Guidelines [Colour figure can be viewed at wileyonlinelibrary.com]

 TABLE 5
 Prenatal diagnosis rates of conotruncal anomalies from recent studies

	Location	Author	Years	Number of patients	Prenatal diagnosis rate (%)
D-TGA	Texas	Lara	1999-2007	468	10
	Czech Republic	Marek	2000-2006	223	25
	Netherlands	van Velzen	2002-2012	172	36
	Paris	Khoshnood	2005-2008	85	70
	Belgium	De Groote	2006-2014	79	24
TOF	Czech Republic	Marek	2000-2006	142	37
	Netherlands	van Velzen	2002-2012	111	30
	Paris	Khoshnood	2005-2008	60	68
	Belgium	De Groote	2006-2014	117	23
Truncus arteriosus	Boston	Swanson	1992-2007	136	32
	Czech Republic	Marek	2000-2006	47	80
	Netherlands	van Velzen	2002-2012	46	62
PA/IVS	Italy	Tuo	1993-2009	60	60
	Czech Republic	Marek	2000-2006	88	68
cc-TGA	Toronto	Wan	1999-2006	54	29

heterogeneous nature of cardiac diagnoses in the two groups limited the power to detect statistical differences and draw conclusions between pre-intervention course between the prenatal and postnatal diagnosis groups. Prenatal diagnosis of critical CHD has been shown to decrease preoperative mortality in other studies.<sup>12</sup>

### 6 | LIMITATIONS

Given the large number of hospitals delivering infants in San Diego county, infants with postnatal diagnosis of critical CHD that did not survive to admission to our hospital were not able to be identified, as it was outside the scope of our study. Theoretically, the addition of these infants would further decrease the prenatal detection rate in both timeframes.

This study did not aim to encompass all critical CHD, only those detectable by outflow tract imaging. Other critical CHD, such as single ventricle lesions and isolated aortic arch anomalies, were specifically excluded as the authors aimed to highlight the importance of obstetric screening ultrasounds incorporating adequate outflow tract imaging.

#### 7 | CONCLUSIONS

Despite revised obstetrical guidelines highlighting the importance of outflow tract imaging, referrals and prenatal diagnosis of these types of critical CHD remain suboptimal. Education of obstetrical sonographers and practitioners who perform fetal anatomic screening is vital to increase referrals for fetal cardiac evaluation and optimize prenatal detection of critical outflow tract anomalies.

### **ACKNOWLEDGMENTS**

The project was partially supported by the National Institutes of Health, Grant UL1TR001442 of CTSA funding. The content is solely the responsibility of the authors and does not necessarily represent the official views of the National Institutes of Health.

#### **DISCLOSURE STATEMENT**

The authors report no conflicts of interest.

### **AUTHOR CONTRIBUTIONS**

All authors have read and approved the final version of the manuscript.

Concept/Design, Data collection/interpretation, Drafting/revision of article: Sun

Statistics: Proudfoot

Critical revision of article: McCandless

#### ORCID

Heather Y. Sun http://orcid.org/0000-0001-9309-3565

#### REFERENCES

- Hoffman JI, Kaplan S. The incidence of congenital heart disease. J Am Coll Cardiol. 2002;39:1890–1900.
- Oster ME, Lee KA, Honein MA, Riehle-Colarusso T, Shin M, Correa A. Temporal trends in survival among infants with critical congenital heart defects. *Pediatrics*. 2013:131:e1502-e1508.
- Berkley EM, Goens MB, Karr S, Rappaport V. Utility of fetal echocardiography in postnatal management of infants with prenatally diagnosed congenital heart disease. *Prenat Diagn*. 2009;29:654–658.
- Donofrio MT, Moon-Grady AJ, Hornberger LK, et al. Diagnosis and treatment of fetal cardiac disease: a scientific statement from the American Heart Association. Circulation. 2014;129:2183–2242.
- Stumpflen I, Stumpflen A, Wimmer M, Bernaschek G. Effect of detailed fetal echocardiography as part of routine prenatal ultrasonographic screening on detection of congenital heart disease. *Lancet*. 1996;348:854–857.
- International Society of Ultrasound in O, Gynecology. Cardiac screening examination of the fetus: guidelines for performing the 'basic' and 'extended basic' cardiac scan. *Ultrasound Obstet Gynecol*. 2006;27:107–113.
- Punn R, Silverman NH. Fetal predictors of urgent balloon atrial septostomy in neonates with complete transposition. J Am Soc Echocardiogr. 2011;24:425–430.
- Maeno YV, Kamenir SA, Sinclair B, van der Velde ME, Smallhorn JF, Hornberger LK. Prenatal features of ductus arteriosus constriction and restrictive foramen ovale in d-transposition of the great arteries. Circulation. 1999;99:1209–1214.
- Arya B, Levasseur SM, Woldu K, Glickstein JS, Andrews HF, Williams IA. Fetal echocardiographic measurements and the need for neonatal surgical intervention in Tetralogy of Fallot. *Pediatr Cardiol*. 2014;35:810–816.
- Bonnet D, Coltri A, Butera G, et al. Detection of transposition of the great arteries in fetuses reduces neonatal morbidity and mortality. Circulation. 1999;99:916–918.
- Fuchs IB, Muller H, Abdul-Khaliq H, Harder T, Dudenhausen JW, Henrich W. Immediate and long-term outcomes in children with prenatal diagnosis of selected isolated congenital heart defects. Ultrasound Obstet Gynecol. 2007;29:38–43.
- Holland BJ, Myers JA, Woods CR Jr. Prenatal diagnosis of critical congenital heart disease reduces risk of death from cardiovascular compromise prior to planned neonatal cardiac surgery: a metaanalysis. Ultrasound Obstet Gynecol. 2015;45:631–638.
- 13. Bromley B, Estroff JA, Sanders SP, et al. Fetal echocardiography: accuracy and limitations in a population at high and low risk for heart defects. *Am J Obstet Gynecol*. 1992;166:1473–1481.
- American Institute of Ultrasound in M. AIUM practice guideline for the performance of obstetric ultrasound examinations. J Ultrasound Med. 2013;32:1083–1101.
- 15. Tegnander E, Eik-Nes SH. The examiner's ultrasound experience has a significant impact on the detection rate of congenital heart defects at the second-trimester fetal examination. *Ultrasound Obstet Gynecol.* 2006;28:8-14.
- Jaeggi ET, Sholler GF, Jones OD, Cooper SG. Comparative analysis
  of pattern, management and outcome of pre- versus postnatally diagnosed major congenital heart disease: a population-based study.
  Ultrasound Obstet Gynecol. 2001;17:380–385.
- Vettraino IM, Lee W, Bronsteen RA, Comstock CH. Sonographic evaluation of the ventricular cardiac outflow tracts. J Ultrasound Med. 2005;24:566.

- Levy DJ, Pretorius DH, Rothman A, et al. Improved prenatal detection of congenital heart disease in an integrated health care system. Pediatr Cardiol. 2013;34:670–679.
- Sklansky MS, Berman DP, Pruetz JD, Chang RK. Prenatal screening for major congenital heart disease: superiority of outflow tracts over the 4-chamber view. J Ultrasound Med. 2009;28:889–899.
- 20. Friedberg MK, Silverman NH, Moon-Grady AJ, et al. Prenatal detection of congenital heart disease. *J Pediatr.* 2009;155;26–31:31 e1.
- Wan AW, Jevremovic A, Selamet Tierney ES, et al. Comparison of impact of prenatal versus postnatal diagnosis of congenitally corrected transposition of the great arteries. Am J Cardiol. 2009:104:1276-1279.
- Swanson TM, Selamet Tierney ES, Tworetzky W, Pigula F, McElhinney DB. Truncus arteriosus: diagnostic accuracy, outcomes, and impact of prenatal diagnosis. *Pediatr Cardiol*. 2009;30:256–261.
- Marek J, Tomek V, Skovranek J, Povysilova V, Samanek M. Prenatal ultrasound screening of congenital heart disease in an unselected national population: a 21-year experience. *Heart*. 2011;97:124–130.
- Khoshnood B, Lelong N, Houyel L, et al. Impact of prenatal diagnosis on survival of newborns with four congenital heart defects: a prospective, population-based cohort study in France (the EPICARD Study). BMJ Open. 2017;7:e018285.
- van Velzen CL, Clur SA, Rijlaarsdam ME, et al. Prenatal detection of congenital heart disease-results of a national screening programme. BJOG. 2016;123:400–407.
- 26. De Groote K, Vanhie E, Roets E, et al. Outcome after prenatal and postnatal diagnosis of complex congenital heart defects and the influence of genetic anomalies. *Prenat Diagn*. 2017;37:983–991.
- 27. Lara DA, Fixler DE, Ethen MK, Canfield MA, Nembhard WN, Morris SA. Prenatal diagnosis, hospital characteristics, and mortality in transposition of the great arteries. *Birth Defects Res A Clin Mol Teratol.* 2016;106:739–748.
- Tuo G, Volpe P, Bondanza S, et al. Impact of prenatal diagnosis on outcome of pulmonary atresia and intact ventricular septum. J Matern Fetal Neonatal Med. 2012;25:669–674.
- Zhang YF, Zeng XL, Zhao EF, Lu HW. Diagnostic value of fetal echocardiography for congenital heart disease: a systematic review and meta-analysis. *Medicine (Baltimore)*. 2015;94:e1759.

- Carvalho JS, Allan LD, Chaoui R, et al. ISUOG Practice Guidelines (updated): sonographic screening examination of the fetal heart. Ultrasound Obstet Gynecol. 2013;41:348–359.
- 31. Meyer-Wittkopf M, Cooper S, Sholler G. Correlation between fetal cardiac diagnosis by obstetric and pediatric cardiologist sonographers and comparison with postnatal findings. *Ultrasound Obstet Gynecol.* 2001;17:392–397.
- 32. Lai CW, Chau AK, Lee CP. Comparing the accuracy of obstetric sonography and fetal echocardiography during pediatric cardiology consultation in the prenatal diagnosis of congenital heart disease. *J Obstet Gynaecol Res.* 2016;42:166–171.
- 33. Gelehrter S, Owens ST, Russell MW, van der Velde ME, Gomez-Fifer C. Accuracy of the fetal echocardiogram in double-outlet right ventricle. *Congenit Heart Dis.* 2007;2:32–37.
- Galindo A, Mendoza A, Arbues J, Graneras A, Escribano D, Nieto O. Conotruncal anomalies in fetal life: accuracy of diagnosis, associated defects and outcome. Eur J Obstet Gynecol Reprod Biol. 2009;146:55-60.
- 35. Dominguez-Manzano P, Mendoza A, Herraiz I, et al. Transposition of the great arteries in fetal life: accuracy of diagnosis and short-term outcome. *Fetal Diagn Ther.* 2016;40:268–276.
- Donofrio MT, Levy RJ, Schuette JJ, et al. Specialized delivery room planning for fetuses with critical congenital heart disease. Am J Cardiol. 2013;111:737–747.
- 37. Dominguez-Manzano P, Herraiz I, Mendoza A, et al. Impact of prenatal diagnosis of transposition of the great arteries on postnatal outcome. *J Matern Fetal Neonatal Med.* 2017;30:2858–2863.
- Pruetz JD, Carroll C, Trento LU, et al. Outcomes of critical congenital heart disease requiring emergent neonatal cardiac intervention. Prenat Diagn. 2014;34:1127–1132.

How to cite this article: Sun HY, Proudfoot JA, McCandless RT. Prenatal detection of critical cardiac outflow tract anomalies remains suboptimal despite revised obstetrical imaging guidelines. *Congenital Heart Disease*. 2018;13:748–756. https://doi.org/10.1111/chd.12648